THIRTEENTH EDITION

Grant's DISSECTOR

PATRICK W. TANK



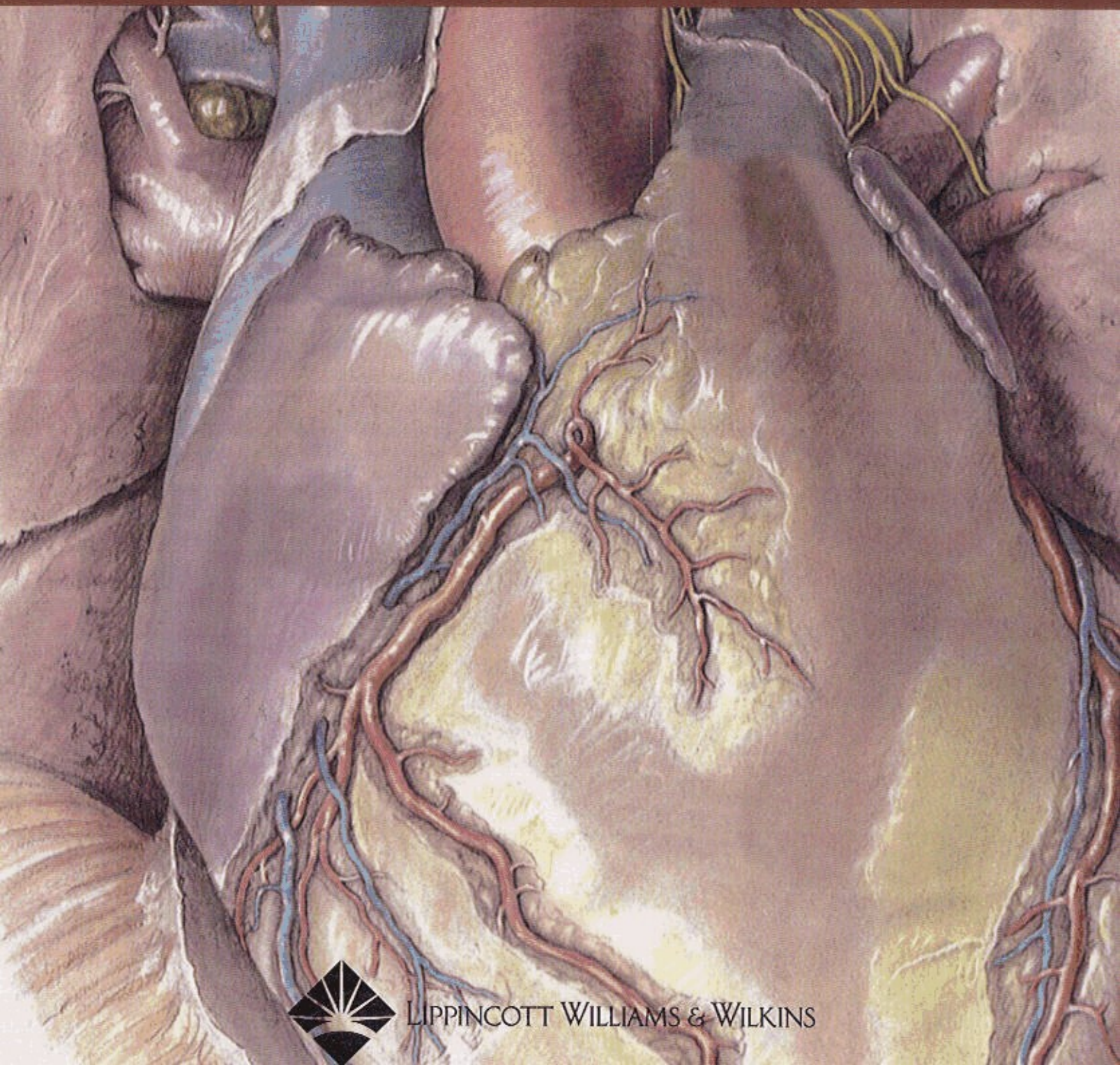

LIPPINCOTT WILLIAMS & WILKINS

CONTENTS

Preface / ix
Acknowledgments / xi

INTRODUCTION

1 THE BACK

- SURFACE ANATOMY / 4
- SKELETON OF THE BACK / 4
- SKIN AND SUPERFICIAL FASCIA / 6
 - Before you dissect . . . / 6
 - Dissection Instructions / 7
 - *Skin Incisions* / 7
 - *Superficial Fascia* / 7
 - After you dissect . . . / 7
- SUPERFICIAL MUSCLES OF THE BACK / 7
 - Before you dissect . . . / 7
 - Dissection Instructions / 8
 - *Trapezius Muscle* / 8
 - *Latissimus Dorsi Muscle* / 8
 - *Rhomboid Major and Rhomboid Minor Muscles* / 9
 - *Levator Scapulae Muscle* / 9
 - After you dissect . . . / 9
- INTERMEDIATE MUSCLES OF THE BACK / 9
 - Dissection Instructions / 9
- DEEP MUSCLES OF THE BACK / 9
 - Before you dissect . . . / 9
 - Dissection Instructions / 10
 - *Splenius Muscle* / 10
 - *Semispinalis Capitis Muscle* / 10
 - *Erector Spinae Muscle* / 10
 - *Transversospinal Group of Muscles* / 10
 - After you dissect . . . / 11
- SUBOCCIPITAL REGION / 11
 - Before you dissect . . . / 11
 - Dissection Instructions / 11
 - After you dissect . . . / 12
- VERTEBRAL CANAL, SPINAL CORD AND MENINGES / 12
 - Before you dissect . . . / 12
 - Dissection Instructions / 12
 - *Spinal Meninges* / 12
 - After you dissect . . . / 14

2 THE UPPER LIMB

- SURFACE ANATOMY / 15
- SUPERFICIAL VEINS AND CUTANEOUS NERVES / 15
 - Before you dissect . . . / 15
 - Dissection Instructions / 15
 - *Skin Incisions* / 15
 - *Superficial Veins* / 16
 - *Cutaneous Nerves* / 16
 - After you dissect . . . / 17
- SUPERFICIAL GROUP OF BACK MUSCLES / 17
- SCAPULAR REGION / 17
 - Before you dissect . . . / 17
 - *Skeleton of the Scapular Region* / 17
 - Dissection Instructions / 18
 - After you dissect . . . / 19
- PECTORAL REGION / 19
- AXILLA / 19
 - Before you dissect . . . / 19
 - Dissection Instructions / 20
 - *Axillary Artery* / 20
 - *Brachial Plexus* / 21
 - After you dissect / 22
- ARM AND CUBITAL FOSSA / 22
 - Before you dissect . . . / 22
 - *Skeleton of the Arm and Cubital Region* / 22
 - Dissection Instructions / 23
 - *Anterior Compartment of the Arm* / 23
 - *Cubital Fossa* / 24
 - *Posterior Compartment of the Arm* / 25
 - After you dissect . . . / 26
- FLEXOR REGION OF THE FOREARM / 26
 - Before you dissect / 26
 - *Skeleton of the Forearm* / 27
 - Dissection Instructions / 27
 - *Superficial Group of Flexor Muscles* / 27
 - *Vessels and Nerves* / 28
 - *Deep Group of Flexor Muscles* / 29
 - After you dissect . . . / 29
- PALM OF THE HAND / 30
 - Before you dissect . . . / 30
 - *Skeleton of the Hand* / 30
 - Dissection Instructions / 30
 - *Superficial Palm* / 30
 - *Carpal Tunnel* / 31
 - *Thenar Muscles* / 33
 - *Hypothenar Muscles* / 33
 - *Deep Palm* / 34
 - After you dissect . . . / 35
- EXTENSOR REGION OF THE FOREARM AND DORSUM OF THE HAND / 35
 - Before you dissect . . . / 35
 - Dissection Instructions / 35
 - *Superficial Group of Extensor Muscles* / 35
 - *Deep Group of Extensor Muscles* / 35
 - After you dissect . . . / 36
- JOINTS OF THE UPPER LIMB / 37
 - Before you dissect . . . / 37
 - Dissection Instructions / 37
 - *Sternoclavicular Joint* / 37
 - *Acromioclavicular Joint* / 37
 - *Glenohumeral Joint* / 37
 - *Elbow Joint and Proximal Radioulnar Joint* / 39

- *Intermediate Radioulnar Joint* / 39
- *Distal Radioulnar Joint* / 39
- *Wrist Joint* / 40
- *Metacarpophalangeal Joints* / 40
- *Interphalangeal Joints* / 41

3 THE THORAX

SURFACE ANATOMY / 42

SKELETON OF THE THORAX / 42

PECTORAL REGION / 43

Before you dissect. . . / 43

Dissection Instructions / 43

- *Skin Incisions* / 43
- *Breast* / 43
- *Superficial Fascia* / 44

After you dissect . . . / 45

MUSCLES OF THE PECTORAL REGION / 45

Before you dissect. . . / 45

Dissection Instructions / 45

After you dissect . . . / 46

INTERCOSTAL SPACE AND INTERCOSTAL MUSCLES / 46

Before you dissect. . . / 46

Dissection Instructions / 46

After you dissect . . . / 47

REMOVAL OF THE ANTERIOR THORACIC WALL / 47

Before you dissect. . . / 47

Dissection Instructions / 48

After you dissect . . . / 48

PLEURAL CAVITIES / 48

Before you dissect. . . / 48

Dissection Instructions / 49

After you dissect . . . / 49

LUNGS / 50

Before you dissect. . . / 50

Dissection Instructions / 50

- *Lungs in the Thorax* / 50
- *Removal of the Lungs* / 50

After you dissect . . . / 51

MEDIASTINUM / 52

Before you dissect. . . / 52

Dissection Instructions / 52

MIDDLE MEDIASTINUM / 52

Before you dissect. . . / 52

Dissection Instructions / 52

- *Heart in the Thorax* / 52
- *Removal of the Heart* / 54

After you dissect . . . / 54

EXTERNAL FEATURES OF THE HEART / 54

Before you dissect. . . / 54

Dissection Instructions / 54

- *Surface Features* / 54
- *Cardiac Veins* / 55
- *Coronary Arteries* / 55

After you dissect . . . / 56

INTERNAL FEATURES OF THE HEART / 56

Before you dissect. . . / 56

Dissection Instructions / 56

• *Right Atrium* / 56

• *Right Ventricle* / 57

• *Left Atrium* / 58

• *Left Ventricle* / 58

After you dissect . . . / 59

SUPERIOR MEDIASTINUM / 59

Before you dissect. . . / 59

Dissection Instructions / 60

After you dissect . . . / 61

POSTERIOR MEDIASTINUM / 61

Before you dissect. . . / 61

Dissection Instructions / 61

After you dissect . . . / 63

4 ABDOMEN

SURFACE ANATOMY / 64

SUPERFICIAL FASCIA OF THE ANTEROLATERAL ABDOMINAL WALL / 65

Before you dissect . . . / 65

Dissection Instructions / 65

- *Skin Incisions* / 65
- *Superficial Fascia* / 65

After you dissect . . . / 66

MUSCLES OF THE ANTEROLATERAL ABDOMINAL WALL / 66

Before you dissect . . . / 66

- *Skeleton of the Abdominal Wall* / 66

Dissection Instructions / 67

- *External Oblique Muscle* / 67
- *Internal Oblique Muscle* / 67
- *Transversus Abdominis Muscle* / 69
- *Deep Inguinal Ring* / 69
- *Rectus Abdominis Muscle* / 70

After you dissect . . . / 72

LABIUM MAJUS IN THE FEMALE; SCROTUM, SPERMATIC CORD, AND TESTIS IN THE MALE / 72

Before you dissect . . . / 72

Dissection Instructions / 72

- *Male and Female Cadavers* / 72
- *Male Cadaver* / 72
- *Spermatic Cord* / 72
- *Testis* / 73

After you dissect . . . / 73

REFLECTION OF THE ABDOMINAL WALL / 73

Before you dissect . . . / 73

Dissection Instructions / 74

PERITONEUM AND PERITONEAL CAVITY / 74

Before you dissect . . . / 74

Dissection Instructions / 75

- *Abdominal Viscera* / 75
- *Peritoneum* / 76

After you dissect . . . / 77

CELIAC TRUNK, STOMACH, SPLEEN, LIVER, AND GALLBLADDER / 77

Before you dissect . . . / 77

Dissection Instructions / 77

- *Celiac Trunk* / 78
- *Spleen* / 80
- *Liver* / 80

- Gallbladder / 81
- After you dissect . . . / 82
- SUPERIOR MESENTERIC ARTERY AND SMALL INTESTINE / 82
 - Before you dissect . . . / 82
 - Dissection Instructions / 82
 - Superior Mesenteric Artery / 82
 - Small Intestine / 83
 - After you dissect . . . / 84
- INFERIOR MESENTERIC ARTERY AND LARGE INTESTINE / 84
 - Before you dissect . . . / 84
 - Dissection Instructions / 84
 - Inferior Mesenteric Artery / 84
 - Large Intestine / 85
 - After you dissect . . . / 86
- DUODENUM, PANCREAS, AND HEPATIC PORTAL VEIN / 86
 - Before you dissect . . . / 86
 - Dissection Instructions / 86
 - Duodenum / 86
 - Pancreas / 86
 - Hepatic Portal Vein / 87
 - After you dissect . . . / 88
- REMOVAL OF THE GASTROINTESTINAL TRACT / 88
 - Before you dissect . . . / 88
 - Dissection Instructions / 88
 - After you dissect . . . / 89
- POSTERIOR ABDOMINAL VISCERA / 89
 - Before you dissect . . . / 89
 - Dissection Instructions / 90
 - Kidneys / 90
 - Suprarenal Glands / 91
 - Abdominal Aorta and Inferior Vena Cava / 92
 - After you dissect . . . / 92
- POSTERIOR ABDOMINAL WALL / 93
 - Before you dissect . . . / 93
 - Dissection Instructions / 93
 - Lumbar plexus / 93
 - Sympathetic Trunk / 94
 - After you dissect . . . / 94
- DIAPHRAGM / 94
 - Before you dissect . . . / 94
 - Dissection Instructions / 94
 - After you dissect . . . / 95

5 THE PELVIS AND PERINEUM

- Superficial Perineal Pouch / 100
- Penis / 101
- Spongy Urethra / 102
- Deep Perineal Pouch / 103
- After you dissect . . . / 103
- MALE PELVIC CAVITY / 103
 - Before you dissect. . . / 103
 - Dissection Instructions / 104
 - Peritoneum / 104
 - Section of the Pelvis / 104
 - Male Internal Genitalia / 104
 - After you dissect . . . / 105
- URINARY BLADDER, RECTUM, AND ANAL CANAL / 105
 - Before you dissect. . . / 105
 - Dissection Instructions / 105
 - Urinary Bladder / 105
 - Rectum and Anal Canal / 106
 - After you dissect . . . / 107
- INTERNAL ILIAC ARTERY AND SACRAL PLEXUS / 107
 - Before you dissect. . . / 107
 - Dissection Instructions / 107
 - Blood Vessels / 107
 - Nerves / 108
 - After you dissect . . . / 109
- PELVIC DIAPHRAGM / 109
 - Before you dissect. . . / 109
 - Dissection Instructions / 109
 - After you dissect . . . / 110
- FEMALE UROGENITAL TRIANGLE / 110
 - Before you dissect. . . / 110
 - Dissection Instructions / 110
 - External Genitalia / 110
 - Skin removal / 110
 - Superficial Perineal Pouch and Clitoris / 111
 - Deep Perineal Pouch. . . / 112
 - After you dissect . . . / 113
- FEMALE PELVIC CAVITY / 113
 - Before you dissect. . . / 113
 - Dissection Instructions / 113
 - Peritoneum / 113
 - Section of the Pelvis / 114
 - Female Internal Genitalia / 115
 - After you dissect . . . / 116
- URINARY BLADDER, RECTUM, AND ANAL CANAL / 116
 - Before you dissect. . . / 116
 - Dissection Instructions / 116
 - Urinary Bladder / 116
 - Rectum and Anal Canal / 117
 - After you dissect . . . / 118
- INTERNAL ILIAC ARTERY AND SACRAL PLEXUS / 118
 - Before you dissect. . . / 118
 - Dissection Instructions / 118
 - Blood Vessels / 118
 - Nerves / 119
 - After you dissect . . . / 120
- PELVIC DIAPHRAGM / 120
 - Before you dissect. . . / 120

Dissection Instructions / 120
After you dissect . . . / 121

6 THE LOWER LIMB

  SURFACE ANATOMY / 122

  SUPERFICIAL VEINS AND CUTANEOUS NERVES / 122

Before you dissect . . . / 122

Dissection Instructions / 122

- *Skin Incisions* / 122
- *Superficial Fascia of the Posterior Lower Limb* / 123
- *Superficial Fascia of the Anterior Lower Limb* / 124

After you dissect . . . / 125

  ANTERIOR COMPARTMENT OF THE THIGH / 125

Before you dissect . . . / 125

- *Skeleton of the Thigh* / 125
- Dissection Instructions / 125
- *Saphenous Opening* / 125
 - *Femoral Triangle* / 126
 - *Adductor Canal* / 128
 - *Quadriceps Femoris Muscle* / 128

After you dissect . . . / 129

  MEDIAL COMPARTMENT OF THE THIGH / 129

Before you dissect . . . / 129

Dissection Instructions / 129

After you dissect . . . / 130

  GLUTEAL REGION / 130

Before you dissect . . . / 130

- *Skeleton of the Gluteal Region* / 130

Dissection Instructions / 131

After you dissect . . . / 133

  POSTERIOR COMPARTMENT OF THE THIGH / 133

Before you dissect . . . / 133

- *Skeleton of the Posterior Thigh* / 134
- Dissection Instructions / 134
- *Posterior Thigh* / 134
 - *Popliteal Fossa* / 134

After you dissect . . . / 136

  LEG AND DORSUM OF THE FOOT / 136

Skeleton of the Leg . . . / 136

  ANTERIOR COMPARTMENT OF THE LEG AND DORSUM OF THE FOOT / 137

Before you dissect . . . / 137

Dissection Instructions / 137

After you dissect . . . / 139

  LATERAL COMPARTMENT OF THE LEG / 139

Before you dissect . . . / 139

Dissection Instructions / 139

After you dissect . . . / 139

  POSTERIOR COMPARTMENT OF THE LEG / 140

Before you dissect . . . / 140

Dissection Instructions / 140

After you dissect . . . / 141

  SOLE OF THE FOOT / 142

Before you dissect . . . / 142

Dissection Instructions / 142

- *Plantar Aponeurosis and Cutaneous Nerves* / 142
- *First Layer of Plantar Muscles* / 142
- *Second Layer of Plantar Muscles* / 143
- *Third Layer of Plantar Muscles* / 143

- *Fourth Layer of Plantar Muscles* / 144

After you dissect . . . / 144

  JOINTS OF THE LOWER LIMB / 145

Before you dissect . . . / 145

Dissection Instructions / 145

- *Hip Joint* / 145
- *Knee Joint* / 146
- *Ankle Joint* / 147
- *Joints of Inversion and Eversion* / 149

7 THE HEAD AND NECK

  SURFACE ANATOMY / 150

  SKULL / 150

Anterior View of the Skull / 150

Lateral View of the Skull / 150

Superior View of the Skull / 152

  FACE / 152

Before you dissect . . . / 152

Dissection Instructions / 153

- *Skin Incisions* / 153
- *Superficial Fascia of the Face* / 153
- *Facial Nerve* / 153
- *Facial Artery and Vein* / 154
- *Muscles Around the Orbital Opening* / 154
- *Muscles around the Oral Opening* / 155
- *Lower Lip* / 155
- *Sensory Nerves of the Face* / 155

After you dissect . . . / 156

  SCALP / 156

Before you dissect . . . / 156

Dissection Instructions / 156

After you dissect . . . / 157

  INTERIOR OF THE SKULL / 158

Before you dissect . . . / 158

Dissection Instructions / 158

- *Removal of the Calvaria* / 158
- *Removal of a Wedge of Occipital Bone* / 158
- *Cranial Meninges* / 159

After you dissect . . . / 161

  REMOVAL OF THE BRAIN / 161

Before you dissect . . . / 161

Dissection Instructions / 161

  DURAL INFOLDINGS AND DURAL VENOUS SINUSES / 163

Before you dissect . . . / 163

Dissection Instructions / 163

- *Dural Infoldings* / 163
- *Dural Venous Sinuses* / 163

After you dissect . . . / 163

  GROSS ANATOMY OF THE BRAIN / 163

Before you dissect . . . / 163

Dissection Instructions / 164

After you dissect . . . / 164

  CRANIAL FOSSAE / 164

Before you dissect . . . / 164

- *Skeleton of the Cranial Base* / 164

Dissection Instructions / 166

- *Anterior Cranial Fossa* / 166
- *Middle Cranial Fossa* / 166

- *Posterior Cranial Fossa* / 168
- After you dissect . . . / 168
- ✚ ORBIT / 168
 - Before you dissect . . . / 168
 - *Skeleton of the Orbit* / 168
 - *Surface Anatomy of the Eyeball, Eyelids, and Lacrimal Apparatus* / 169
 - Dissection Instructions / 170
 - *Eyelid and Lacrimal Apparatus* / 170
 - *Right Orbit from the Superior Approach* / 171
 - *Left Orbit from the Anterior Approach* / 173
 - After you dissect . . . / 174
- ✚ POSTERIOR TRIANGLE OF THE NECK / 174
 - Before you dissect . . . / 174
 - Dissection Instructions / 174
 - *Skin Incisions* / 174
 - *Structures in the Posterior Triangle* / 174
 - After you dissect . . . / 176
- ✚ ANTERIOR TRIANGLE OF THE NECK / 176
 - Before you dissect . . . / 176
 - *Bones and Cartilages* / 176
 - Dissection Instructions / 177
 - *Superficial Fascia* / 177
 - *Muscular Triangle* / 177
 - *Carotid Triangle* / 178
 - *Submandibular Triangle* / 179
 - *Submental Triangle* / 180
 - After you dissect . . . / 180
- ✚ THYROID AND PARATHYROID GLANDS / 180
 - Before you dissect . . . / 180
 - Dissection Instructions / 180
 - After you dissect . . . / 181
- ✚ ROOT OF THE NECK / 181
 - Before you dissect . . . / 181
 - Dissection Instructions / 181
 - After you dissect . . . / 183
- ✚ PAROTID REGION / 184
 - Before you dissect . . . / 184
 - *Skeleton of the Parotid Region* / 184
 - Dissection Instructions / 184
 - After you dissect . . . / 185
- ✚ TEMPORAL REGION / 185
 - Before you dissect . . . / 185
 - *Skeleton of the Temporal Region* / 185
 - Dissection Instructions / 186
 - *Removal of the Zygomatic Arch* / 186
 - *Temporal Fossa* / 187
 - *Infratemporal Fossa* / 187
 - *Temporomandibular Joint* / 189
 - After you dissect . . . / 189
- ✚ CRANIOVERTEBRAL JOINTS AND REMOVAL OF THE HEAD / 189
 - Before you dissect . . . / 189
 - *Skeleton of the Suboccipital Region* / 189
 - Dissection Instructions / 190
 - *Retropharyngeal Space* / 190
 - *Craniovertebral Joints* / 190
 - *Removal of the Head* / 191
 - *Prevertebral and Lateral Vertebral Regions* / 191
 - After you dissect . . . / 192
- ✚ PHARYNX / 192
 - Before you dissect . . . / 192
 - Dissection Instructions / 192
 - *Muscles of the Pharyngeal Wall* / 192
 - *Bisection of the Head* / 194
 - *Internal Aspect of the Pharynx* / 194
 - After you dissect . . . / 195
- ✚ NOSE AND NASAL CAVITY / 195
 - Before you dissect . . . / 195
 - *Skeleton of the Nasal Cavity* / 195
 - Dissection Instructions / 196
 - *External Nose* / 196
 - *Nasal Cavity* / 196
 - *Nasal Septum* / 196
 - *Lateral Wall of the Nasal Cavity* / 197
 - After you dissect . . . / 198
- ✚ HARD PALATE AND SOFT PALATE / 198
 - Before you dissect . . . / 198
 - *Skeleton of the Palate* / 199
 - Dissection Instructions / 199
 - *Soft Palate* / 199
 - *Tonsillar Bed* / 201
 - *Sphenopalatine Foramen and Pterygopalatine Fossa* / 201
 - After you dissect . . . / 202
- ✚ ORAL REGION / 202
 - Before you dissect . . . / 202
 - *Surface Anatomy of the Oral Vestibule* / 202
 - *Surface Anatomy of the Oral Cavity Proper* / 202
 - Dissection Instructions / 203
 - *Tongue* / 203
 - *Bisection of the Mandible and Floor of the Mouth* / 203
 - *Sublingual Region* / 203
 - After you dissect . . . / 204
- ✚ LARYNX / 205
 - Before you dissect . . . / 205
 - *Skeleton of the Larynx* / 205
 - Dissection Instructions / 206
 - *Intrinsic Muscles of the Larynx* / 206
 - *Interior of the Larynx* / 207
 - After you dissect . . . / 207
- ✚ EAR / 208
 - Before you dissect . . . / 208
 - *Temporal Bone* / 208
 - Dissection Instructions / 208
 - *External Ear* / 208
 - *Middle Ear* / 208
 - *Internal Ear* / 210
 - After you dissect . . . / 210