OSTERHOUDT  
PERRONE  
DeROOS  
HENRETIC

# Toxicology Pearls



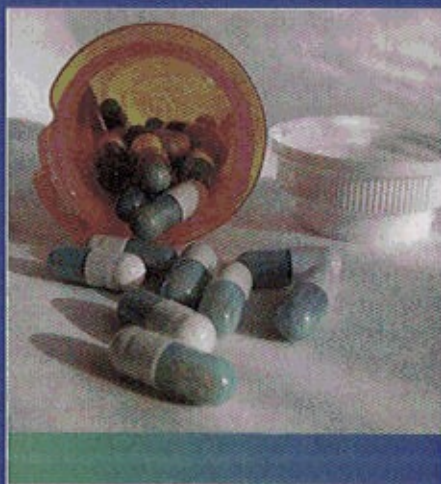

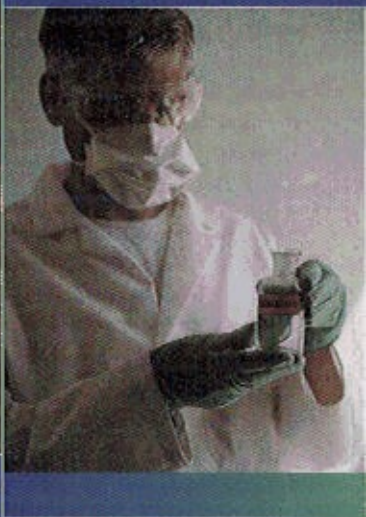

The Pearls Series®

# CONTENTS

Patient	Page
1. A 17-month-old boy found unresponsive .....	1
2. A 14-year-old girl with headache and vomiting .....	4
3. A 37-year-old man with an unusual intravenous injection .....	7
4. A 3-year-old boy with exploratory drug ingestion .....	11
5. A 44-year-old man with altered mental status and hypotension .....	14
6. A 29-year-old man with decreased consciousness and bradycardia .....	17
7. A 29-year-old camper with bruising, swelling, and severe leg pain .....	20
8. A 45-year-old woman passed out in the back seat of a car .....	24
9. A 27-year-old woman who has collapsed .....	28
10. A 2½-year-old boy who drank drain opener .....	32
11. A 2-year-old girl with status epilepticus .....	34
12. A 40-year-old woman with hypoglycemia and lactic acidosis .....	37
13. An agitated youth from Jamaica .....	40
14. A 28-year-old man with a tremor and a seizure .....	43
15. A 38-year-old woman with bizarre behavior on the job .....	46
16. A 46-year-old man with auditory hallucinations .....	49
17. A toddler in status epilepticus .....	52
18. A 52-year-old man with a swollen tongue .....	56
19. A 58-year-old man with a large anion gap metabolic acidosis .....	59
20. A 35-year-old man with chest pain .....	63
21. An 11-day-old boy with cyanosis .....	66
22. A 34-year-old man with palpitations .....	69
23. A 4-year-old girl with a cough after drinking from a soda bottle .....	72
24. A 20-year-old pregnant woman 20 hours after acetaminophen overdose .....	74
25. A 2½-year-old boy with a verapamil ingestion .....	78
26. A 45-year-old woman with a pale and painful fingertip .....	82
27. A 22-year-old man who has inhaled hair spray .....	85
28. A 52-year-old man with vomiting, diarrhea, sweating, and tremor .....	88
29. A 34-year-old man with gastroenteritis .....	92
30. Two men collapse in an area that smells of rotten eggs .....	94
31. A 54-year-old man with muscle weakness and altered mental status .....	97
32. A 20-year-old man with agitated delirium .....	100
33. An 82-year-old man with suicidal ingestion of antidysrhythmia medication .....	104
34. A 7-year-old with rapidly progressive paralysis .....	107
35. A 2-year-old boy with a swollen mouth .....	110
36. A 16-year-old boy with painful, bullous skin lesions .....	113
37. A 7-month-old boy with a necrotizing skin lesion .....	116
38. A 77-year-old woman with nausea, vomiting, and dizziness .....	118
39. A 5-month-old male collie dog with coma .....	122
40. A toddler with bizarre behavior and slurred speech .....	125
41. A 32-year-old man with crampy abdominal pain .....	129
42. An 18-month-old boy with household cleaner ingestion .....	132
43. A 57-year-old woman with depression, diarrhea, and tremors .....	135
44. A 67-year-old man with abdominal cramping and diarrhea .....	139
45. A 32-year-old carwash employee with finger pain .....	142
46. A 15-year-old boy with altered mental status .....	145
47. A 26-year-old woman with nausea and vomiting after eating mushrooms .....	147
48. A 2-year-old boy who ingested his grandmother's blood sugar pills .....	151

49. A 22-year-old woman found somnolent in a public restroom .....	153
50. A 2-year-old girl with vomiting and metabolic acidosis .....	156
51. A 16-year-old boy with bizarre behavior .....	159
52. A 37-year-old man with a severe coagulopathy .....	162
53. A 46-year-old firefighter with profound weakness .....	166
54. A victim of a subway "explosion" .....	168
55. A 19-year-old woman with bipolar disorder and newly altered mentation .....	173
56. A 15-year-old boy with fever, obtundation, and trembling .....	176
57. A 3½-month-old boy with fussiness, poor feeding, and poor tone .....	179
58. A 32-year-old man who cannot move his neck .....	182
59. A 32-year-old woman who chronically sniffs glue .....	185
60. A 74-year-old man with difficulty breathing .....	188
61. A 14-month-old girl with "Halloween candy poisoning" .....	190
62. A 15-month-old dog with lethargy and red urine .....	193
63. A 13-month-old boy who swallowed a quarter .....	196
64. A 14-year-old girl who ingested acetaminophen .....	198
65. A 5-year-old female cat with lethargy, weakness, and severe dyspnea .....	201
66. A 35-year-old fisherman with an itchy rash .....	205
67. A 56-year-old man with AIDS and metabolic acidosis .....	208
68. An 11-year-old boy with vomiting, weakness, and neck mass .....	211
69. A 4-year-old boy with somnolence .....	214
70. A 36-year-old stone mason with cramping muscle pain, nausea, and diaphoresis .....	218
71. A 26-year-old man who ingested 26 venlafaxine tablets .....	222
72. A 17-month-old boy who ingested a Christmas plant .....	224
73. A 3-week-old girl with hypernatremia .....	226
74. A 15-year-old boy with altered mental status and ventricular bigeminy .....	229
75. A 16-year-old girl who has been "dipping" .....	232
76. An infant with hyponatremia .....	235
Index .....	239