

Flexibook



Pocket Atlas of Radiographic Positioning

Including Positioning for Conventional
Angiography, CT, and MRI

Torsten B. Moeller
Emil Reif

2nd edition

clinical sciences



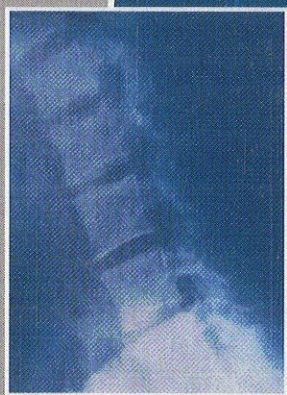

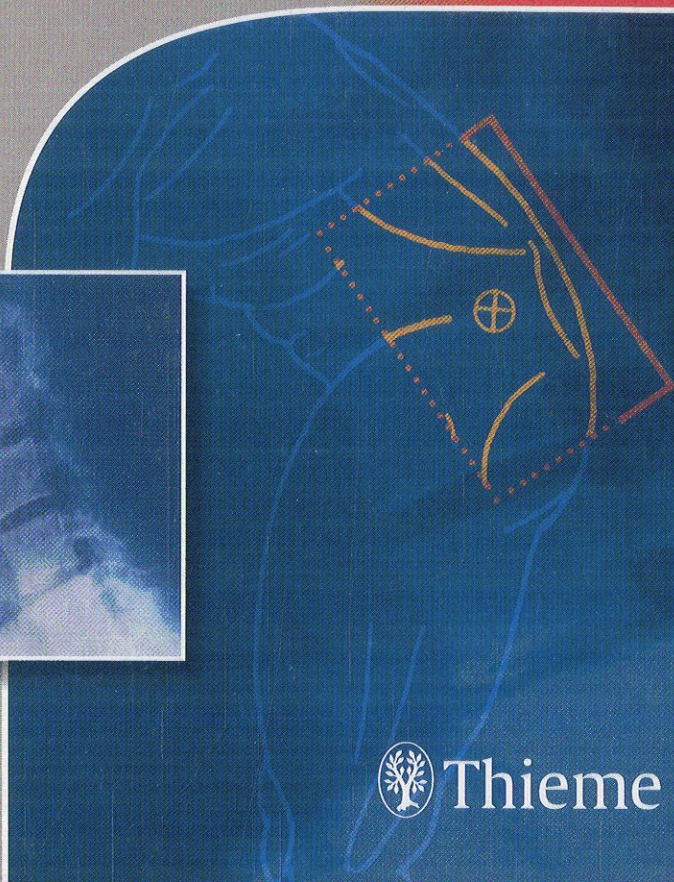

Thieme

1 Skull

Lines of Projection	2	Chin: Ventrodorsal (AP) Projection	20
Skull: PA	4	Nasal Bones: Lateral Projection	22
Skull: Lateral Projection	6	Zygomatic Arch	24
Paranasal Sinuses: Occipitomental Projection	8	Occiput View, Towne Position Comparison View of the Petrous Bones: Altschul Position	27
Paranasal Sinuses: Occipitofrontal (PA) Projection	10	Cranial Base: Axial Projection (Rundström IV and Hirtz Technique) ..	30
Orbits: PA Projection	12	Petrous Bones: Schüller Position	32
Orbits: Rhese Projection	14	Petrous Bones: Stenvers Position	34
Mandible: Clementschitsch Projection (PA Projection)	16	Petrous Bones: Mayer Position	36
Mandible: Lateral Projection	18	Sella: Lateral Projection	38

2 Spine

Cervical Spine: AP Projection	40	Lumbar Spine: Lateral Projection	58
Cervical Spine: AP, Sitting, Lower Jaw Moving	42	Lumbar Spine: Oblique Projection, Recumbent	60
Cervical Spine: Lateral Projection, Seated Erect	44	Lumbar Spine: Functional Studies	62
Cervical Spine: Oblique Projection, Seated Erect	46	Pelvis: AP, Standing	64
Cervical Spine: Functional Views (Flexion and Extension)	48	Iliac Wings (Letournel Projection) of the Pelvis	66
Cervicothoracic Region	50	Obturator View of the Pelvis	68
Thoracic Spine: AP Projection	52	Sacroiliac Joints: Oblique Projection ..	70
Thoracic Spine: Lateral Projection	54	Sacroiliac Joints: AP Projection	72
Lumbar Spine: AP Projection	56	Sacrum: AP Projection	74
		Sacrum and Coccyx: Lateral Projection	76

3 Upper Extremity

Bony Hemithorax: AP, PA, Oblique	78	Clavicle: AP, Upright Position	88
Sternum: PA (Oblique Projection)	82	Clavicle: Oblique (Tangential) Projection	90
Sternum: Lateral Projection	84	Acromioclavicular Joint: AP Projection	92
Acromioclavicular Joints, Bilateral: AP Projection with Weight Bearing	86		

Scapula: AP Projection	94	Forearm: AP Projection.....	128
Scapula: Profile View (Lateral Projection)	96	Forearm: Lateral Projection.....	130
Shoulder Joint: AP Projection	100	Hand: Dorsovolar (PA) Projection ...	132
Shoulder Joint: Axial Projection.....	106	Hand: Oblique Projection.....	134
Shoulder Joint: Tangential Projection	108	Hand: Lateral Projection.....	136
Humerus: AP Projection.....	112	Wrist Joint: Dorsovolar (PA) Projection.....	138
Humerus: Lateral Projection.....	114	Wrist Joint: Lateral Projection	140
Shoulder: Lateral Transthoracic Projection.....	118	Carpal Tunnel.....	142
Elbow Joint: AP Projection	120	Navicular Bone: Four Views.....	144
Elbow Joint: Lateral Projection.....	122	Special View of the Pisiform Bone...	148
Elbow Joint: Axial Projection (Ulnar Sulcus)	124	Metacarpus: Oblique Projection.....	150
Special Views of the Radial Head and of the Coronoid Process of the Ulna..	126	Fingers: Dorsovolar (PA) Projection..	152
		Fingers: Lateral Projection.....	154
		Thumb: Volodorsal (AP) Projection..	156
		Thumb: Lateral Projection.....	158

4 Lower Extremity

Hip: AP Projection	160	Ankle Joint: AP Projection	190
Hip Joint: Axial, Lauenstein Projection.....	162	Ankle Joint: Lateral Projection	192
Femoral Head: Contour View, Schneider Projection.....	165	Ankle Joint: Oblique Projection (Internal and External Rotation)	194
Hip: Axial Projection.....	168	Stress Views of the Ankle.....	196
Femur: AP Projection.....	170	View of the Entire Foot.....	198
Femur: Lateral Projection.....	172	Foot: Lateral Projection.....	200
Knee Joint: AP Projection.....	174	Calcaneus: Lateral Projection	202
Knee Joint: Lateral Projection	176	Calcaneus: Axial Projection.....	204
Tunnel View of the Knee Joint.....	178	Forefoot (Midfoot): Dorsoplantar Projection.....	206
Knee: AP and Lateral Stress Studies..	180	Foot: Oblique Projection.....	208
Patella: Défilé View	182	Great Toe: Dorsoplantar Projection..	210
Lower Leg: AP Projection	184	Toe: Lateral Projection	212
Lower Leg: Lateral Projection	186		
Posterior Foot and Lower Leg Standing, Alignment View	188		

5 Other Noncontrast Diagnostic Studies

Chest: PA Projection.....	214	Abdomen: Supine Position	222
Chest: Lateral Projection	216	Abdomen: Lateral Decubitus Position	224
Chest: Oblique Positions.....	218	Cholecystography.....	226
Abdomen: Upright Projection.....	220	Mammography.....	228

6 Gastrointestinal Examinations

Upper Gastrointestinal Tract.....	234	Colon: Contrast Enema Examination	241
Small Bowel Series:			
Double-Contrast Studies	238		

7 Intravenous Examinations

Intravenous Pyelogram.....	245	Galactography.....	248
----------------------------	-----	--------------------	-----

8 Angiographies

Digital Subtraction Angiography of the Cervical Vessels:		DSA of Cervical Vessels:	
Peripheral Venous Injection	250	Intra-arterial Approach.....	255
DSA of Cervical Vessels:		Peripheral Angiography of the Pelvis and Lower Extremities	258
Central Venous Injection	252	Venogram of the Leg	262

9 Computed Tomography

Planes in Computed Tomography ...	265	CT of the Lumbar Spine (or Thoracic Spine).....	300
CT of the Head.....	266	CT of the Lumbar Spine (or Thoracic Spine), Spiral	304
CT of the Neck.....	268	CT of the Extremities.....	307
CT of the Chest	272	CT of the Extremities, High Resolution	310
CT of the Upper Abdomen	276	CT Angiography of the Thoracic Vessels	314
Combined Abdominal CT.....	280	CT Angiography of the Abdominal Vessels.....	317
CT of the Abdomen	284		
Combined Abdominal and Pelvic CT	288		
CT of the Pelvis	292		
CT of the Cervical Spine	296		

10 Magnetic Resonance Imaging

MRI of the Neurocranium	320	MRI of the Pelvis	348
MRI of the Cervical Spine	330	MRI of the Shoulder	354
MRI of the Lumbar Spine	335	MRI of the Hip	357
MRI of the Chest	341	MRI of the Knee	360
Upper Abdominal MRI (Liver)	344		
List of Abbreviations	363	References	369
Glossary	364	Index	371