Teaching Atlas of Urologic Imaging

Robert A. Older
Matthew J. Bassignani



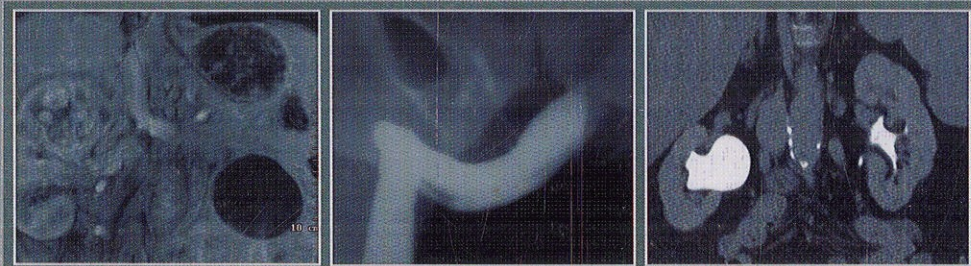

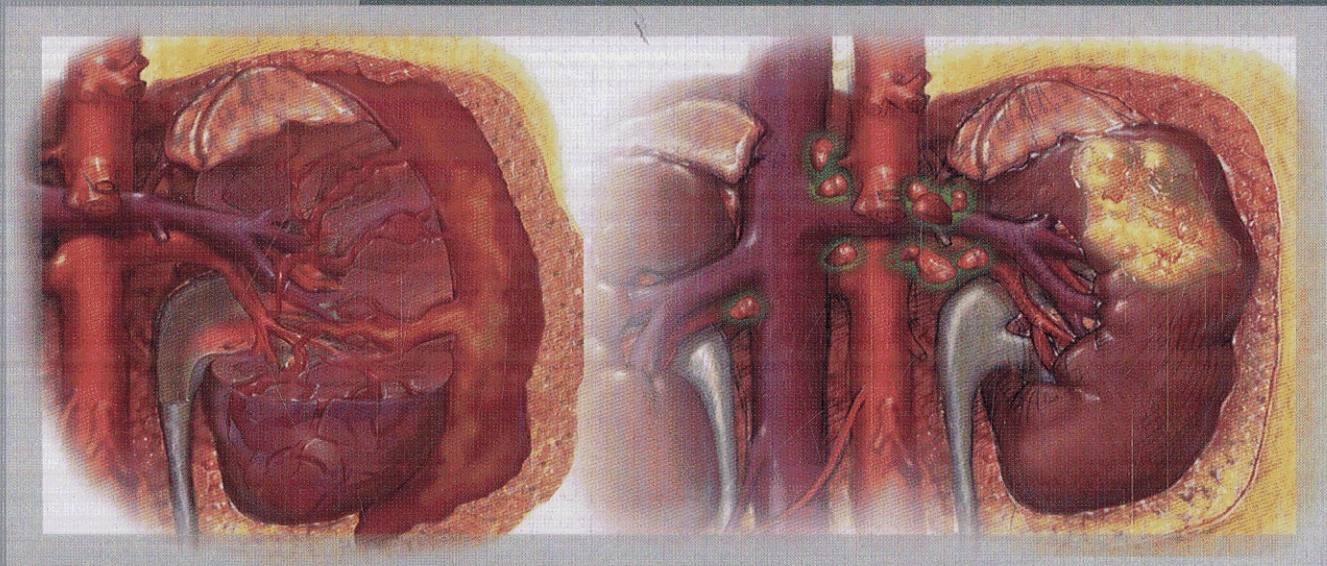

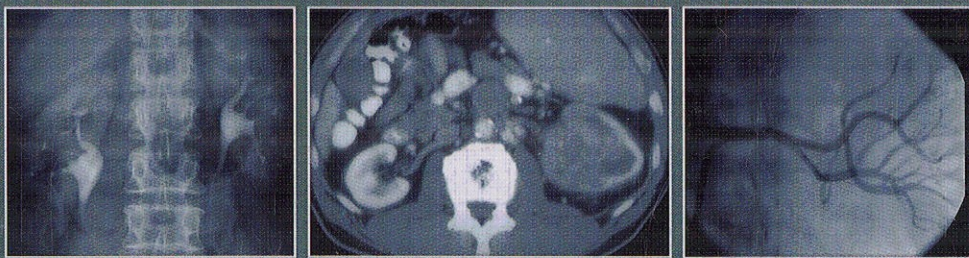

CONTENTS

Preface	xi
Acknowledgments	xii

PART I

Congenital Abnormalities

CASE 1	Complete Duplication	1
CASE 2	Horseshoe Kidney	6
CASE 3	Crossed Fused Ectopia	11
CASE 4	Multicystic Dysplastic Kidney	15
CASE 5	Ureteropelvic Junction Obstruction	19
CASE 6	Calyceal Diverticulum	25
CASE 7	Ureterocele	29

PART II

Contrast Media

CASE 8	Hypotensive Contrast Reaction	33
CASE 9	Contrast-Induced Renal Failure	36
CASE 10	Nephrogenic Systemic Fibrosis	39

PART III

Stone Disease, Obstruction, and Metabolic Abnormalities

CASE 11	Medullary Nephrocalcinosis	43
CASE 12	Cortical Nephrocalcinosis	46
CASE 13	Renal Stones	48
CASE 14	Staghorn Calculi	52
CASE 15	Acute Ureteral Obstruction/Intravenous Pyelogram	55
CASE 16	Acute Ureteral Obstruction/Computed Tomography	57
CASE 17	Obstructing Ureteral Stone/Computed Tomography Stone Protocol	60
CASE 18	Nonobstructing Ureteral Stones/Computed Tomography Stone Protocol	64
CASE 19	Appendicitis/Computed Tomography Stone Protocol	67
CASE 20	Uric Acid Stone	71

PART IV

Urinary Tract Infection

CASE 21	Acute Pyelonephritis, Left Kidney	75
CASE 22	Diffuse Acute Pyelonephritis	77
CASE 23	Acute Pyelonephritis with Abscess	79
CASE 24	Chronic Pyelonephritis	82
CASE 25	Emphysematous Pyelonephritis	85
CASE 26	Xanthogranulomatous Pyelonephritis	88

CASE 27	Tuberculosis.....	91
CASE 28	Emphysematous Cystitis.....	93
CASE 29	Colovesical Fistula	96

PART V

Renal Cystic Disease

CASE 30	Bosniak I, Simple Renal Cyst	99
CASE 31	Bosniak II, Renal Cyst.....	103
CASE 32	Bosniak IIF, Renal Cyst.....	108
CASE 33	Bosniak III, Renal Cyst/Benign Multilocular Cyst	113
CASE 34	Bosniak IV, Cystic Renal Cell Carcinoma	117
CASE 35	Autosomal Dominant Polycystic Kidney Disease	121
CASE 36	Von Hippel-Lindau Disease	125
CASE 37	Localized Cystic Disease	128
CASE 38	Medullary Sponge Kidney	131

PART VI

Solid Renal Neoplasms

CASE 39	Renal Cell Carcinoma, T1	135
CASE 40	Renal Cell Carcinoma, T2N2	140
CASE 41	Renal Cell Carcinoma, T3b.....	144
CASE 42	Renal Cell Carcinoma, T4	148
CASE 43	Oncocytoma	151
CASE 44	Angiomyolipoma	153
CASE 45	Tuberous Sclerosis	158

PART VII

Transitional Cell Carcinoma and Filling Defects

CASE 46	Transitional Cell Carcinoma	163
CASE 47	Multifocal Transitional Cell Carcinoma	168
CASE 48	Transitional Cell Carcinoma of the Ureter/Goblet Sign	171
CASE 49	Transitional Cell Carcinoma of the Bladder	174
CASE 50	Urachal Carcinoma	178
CASE 51	Renal Blood Clots/Filling Defects	181
CASE 52	Normal Papilla/Filling Defects.....	184
CASE 53	Bladder Stones/Filling Defects	186

PART VIII

Urinary Tract Trauma/Upper and Lower Urinary Tract

CASE 54	Subcapsular Hematoma/Grade 1 Renal Injury.....	189
CASE 55	Renal Laceration and Perinephric Hematoma/Grade 2 Renal Injury.....	192
CASE 56	Renal Laceration and Hematoma/Grade 3 Renal Injury.....	195
CASE 57	Renal Laceration and Extravasation/Grade 4 Renal Injury.....	198
CASE 58	Shattered Kidney/Grade 5 Renal Injury.....	202
CASE 59	Intraperitoneal Bladder Rupture	207
CASE 60	Extraperitoneal Bladder Rupture	210
CASE 61	Urethral Injury, Type 2	213
CASE 62	Urethral Injury, Type 3	217
CASE 63	Straddle Injury of the Urethra.....	220

PART IX

Adrenal Abnormalities

CASE 64	Adrenal Adenoma	223
CASE 65	Adrenal Metastasis.....	228
CASE 66	Pheochromocytoma	234
CASE 67	Adrenal Carcinoma	239
CASE 68	Adrenal Pseudocyst.....	244
CASE 69	Myelolipoma	248
CASE 70	Benign Adrenal Hyperplasia with Cushing Syndrome	253
CASE 71	Traumatic Adrenal Hemorrhage	255

PART X

Vascular Abnormalities

CASE 72	Renal Infarct	261
CASE 73	Renal Artery Stenosis	264
CASE 74	Retrocaval Ureter.....	268
CASE 75	Papillary Necrosis.....	271
CASE 76	Radiation Nephropathy.....	274

PART XI

Testicular and Scrotal Abnormalities

CASE 77	Simple Hydrocele.....	277
CASE 78	Orchitis.....	279
CASE 79	Epididymitis.....	281
CASE 80	Testicular Microlithiasis.....	284
CASE 81	Seminoma with Microlithiasis.....	286
CASE 82	Mixed Germ Cell Tumor of Testis	289
CASE 83	Tubular Ectasia of Rete Testis	292
CASE 84	Testicular Torsion.....	295
CASE 85	Epidermoid Cyst of Testis.....	298
CASE 86	Acute Lymphoblastic Leukemia of Testis	300
CASE 87	Testicular Hematoma	303
CASE 88	Variocele	305
CASE 89	Scrotal Hernia.....	308
CASE 90	Metastatic Adenopathy from Testis Tumor	311

PART XII

Miscellaneous

CASE 91	Pelvic Lipomatosis	315
CASE 92	Retroperitoneal Fibrosis	318
CASE 93	Human Immunodeficiency Virus Nephropathy.....	321

Appendix	323
-----------------------	------------

Index	335
--------------------	------------