DIAGNOSTIC PATHOLOGY GASTROINTESTINAL



INCLUDES
AMIRSYS®
eBook ADVANTAGE™
SEARCHABLE CONTENT
REPORTING & STAGING
CRITERIA
SPECIMEN HANDLING TIPS
COMPLETE ANTIBODY
LIST WITH
CONTINUOUS
UPDATES

GREENSON

Lamps • Montgomery • Owens
Polydorides • Lauwers • Purdy
Bihlmeyer • Srivastava

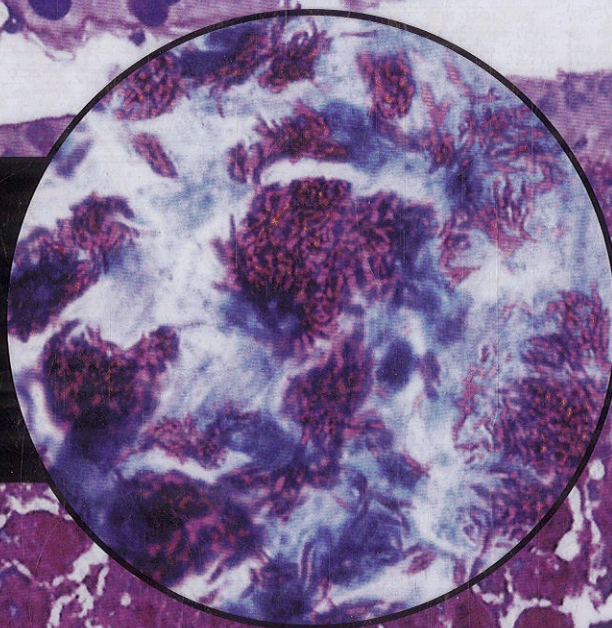

TABLE OF CONTENTS

SECTION 1 Esophagus

Nonneoplastic

Tracheoesophageal Fistula <i>Alexandros D. Polydorides, MD, PhD</i>	1-2
Esophageal Duplication Cyst <i>Alexandros D. Polydorides, MD, PhD</i>	1-4
Inlet Patch <i>Alexandros D. Polydorides, MD, PhD</i>	1-6
Esophageal Webs and Rings <i>Alexandros D. Polydorides, MD, PhD</i>	1-8
Esophageal Diverticula <i>Alexandros D. Polydorides, MD, PhD</i>	1-10
Esophageal Varices <i>Alexandros D. Polydorides, MD, PhD</i>	1-14
Esophageal Tears and Perforations <i>Alexandros D. Polydorides, MD, PhD</i>	1-16
Achalasia <i>Alexandros D. Polydorides, MD, PhD</i>	1-18
Gastroesophageal Reflux Disease <i>Alexandros D. Polydorides, MD, PhD</i>	1-22
Eosinophilic Esophagitis <i>Alexandros D. Polydorides, MD, PhD</i>	1-26
Pill-induced Esophagitis <i>Elizabeth A. Montgomery, MD</i>	1-28
Corrosive Damage (Lye) <i>Elizabeth A. Montgomery, MD</i>	1-30
Sloughing Esophagitis <i>Julianne K. Purdy, MD</i>	1-32
Candidal Esophagitis <i>Laura W. Lamps, MD</i>	1-34
HIV-associated Ulcers <i>Laura W. Lamps, MD</i>	1-36
Barrett Esophagus <i>Elizabeth A. Montgomery, MD</i>	1-38

Neoplastic

Dysplasia in Barrett Esophagus <i>Elizabeth A. Montgomery, MD</i>	1-42
Adenocarcinoma, Esophagus <i>Elizabeth A. Montgomery, MD</i>	1-50
Squamous Papilloma <i>Elizabeth A. Montgomery, MD</i>	1-52

Squamous Dysplasia <i>Elizabeth A. Montgomery, MD</i>	1-54
Squamous Cell Carcinoma, Esophagus <i>Elizabeth A. Montgomery, MD</i>	1-56
Fibrovascular Polyp <i>Elizabeth A. Montgomery, MD</i>	1-58
Granular Cell Tumor <i>Elizabeth A. Montgomery, MD</i>	1-60

SECTION 2 Stomach

Nonneoplastic

Pyloric Stenosis <i>Amitabh Srivastava, MD</i>	2-2
Gastric Antral Vascular Ectasia <i>Amitabh Srivastava, MD</i>	2-4
Dieulafoy Lesion <i>Alexandros D. Polydorides, MD, PhD</i>	2-6
Portal Hypertensive Gastropathy <i>Amitabh Srivastava, MD</i>	2-8
Acute Hemorrhagic Gastritis <i>Gregory Y. Lauwers, MD</i>	2-10
Chemical Gastropathy <i>Gregory Y. Lauwers, MD</i>	2-12
Gastric Mucosal Calcinosi <i>Gregory Y. Lauwers, MD</i>	2-14
Iron Gastropathy <i>Gregory Y. Lauwers, MD</i>	2-16
Gastric Ulcers <i>Gregory Y. Lauwers, MD</i>	2-18
Carditis <i>Amitabh Srivastava, MD</i>	2-20
Helicobacter pylori <i>Gregory Y. Lauwers, MD</i>	2-22
Helicobacter heilmannii <i>Amitabh Srivastava, MD</i>	2-26
Multifocal Atrophic Gastritis <i>Amitabh Srivastava, MD</i>	2-28
Autoimmune Gastritis <i>Gregory Y. Lauwers, MD</i>	2-30
Lymphocytic Gastritis <i>Gregory Y. Lauwers, MD</i>	2-32
Eosinophilic Gastroenteritis <i>Gregory Y. Lauwers, MD</i>	2-34

Granulomatous Gastritis <i>Gregory Y. Lauwers, MD</i>	2-36	Bacterial Overgrowth/Stasis <i>Joel K. Greenson, MD</i>	3-24
Phlegmonous Gastritis <i>Amitabh Srivastava, MD</i>	2-38	Autoimmune Enterocolitis <i>Joel K. Greenson, MD</i>	3-26
Herpes Zoster <i>Laura W. Lamps, MD</i>	2-40	Pouchitis <i>Joel K. Greenson, MD</i>	3-28
Xanthoma <i>Gregory Y. Lauwers, MD</i>	2-42	Whipple Disease <i>Laura W. Lamps, MD</i>	3-30
Fundic Gland Polyp <i>Gregory Y. Lauwers, MD</i>	2-44	Common Variable Immunodeficiency <i>Laura W. Lamps, MD</i>	3-32
Hyperplastic Polyps, Stomach <i>Gregory Y. Lauwers, MD</i>	2-46	Giardia <i>Laura W. Lamps, MD</i>	3-36
Menetrier Disease <i>Gregory Y. Lauwers, MD</i>	2-48	Cryptosporidia <i>Laura W. Lamps, MD</i>	3-38
Zollinger-Ellison Syndrome <i>Gregory Y. Lauwers, MD</i>	2-50	Isospora <i>Laura W. Lamps, MD</i>	3-40

Neoplastic

Adenoma, Stomach <i>Gregory Y. Lauwers, MD</i>	2-52	Yersinia <i>Laura W. Lamps, MD</i>	3-44
Adenocarcinoma, Stomach <i>Gregory Y. Lauwers, MD</i>	2-56	Mycobacterium avium intracellulare <i>Laura W. Lamps, MD</i>	3-48
Adenocarcinoma, Special Variants <i>Gregory Y. Lauwers, MD</i>	2-62	Mycobacterium tuberculosis <i>Laura W. Lamps, MD</i>	3-50
Carcinoid Tumor, Stomach <i>Gregory Y. Lauwers, MD</i>	2-66	Strongyloidiasis <i>Laura W. Lamps, MD</i>	3-52
MALT Lymphoma <i>Scott R. Owens, MD</i>	2-70		
Large Cell Lymphoma <i>Scott R. Owens, MD</i>	2-76	Adenoma, Small Intestine <i>Joel K. Greenson, MD</i>	3-54
Mantle Cell Lymphoma <i>Scott R. Owens, MD</i>	2-80	Adenocarcinoma, Small Intestine <i>Joel K. Greenson, MD</i>	3-56

SECTION 3 Small Intestine

Nonneoplastic

Small Intestine Duplication Cyst <i>Joel K. Greenson, MD</i>	3-2
Meckel Diverticulum <i>Joel K. Greenson, MD</i>	3-4
Gastric Heterotopia <i>Joel K. Greenson, MD</i>	3-6
Ectopic Pancreas <i>Joel K. Greenson, MD</i>	3-8
Microvillous Inclusion Disease <i>Joel K. Greenson, MD</i>	3-10
Necrotizing Enterocolitis <i>Joel K. Greenson, MD</i>	3-12
Primary Lymphangiectasia <i>Joel K. Greenson, MD</i>	3-14
Peptic Duodenitis/Duodenal Ulcer <i>Joel K. Greenson, MD</i>	3-16
Celiac Disease <i>Joel K. Greenson, MD</i>	3-18
Tropical Sprue <i>Joel K. Greenson, MD</i>	3-22

Neoplastic

Carcinoid <i>Joel K. Greenson, MD</i>	3-58
Gangliocytic Paraganglioma <i>Elizabeth A. Montgomery, MD</i>	3-64
Enteropathy-associated T-Cell Lymphoma <i>Scott R. Owens, MD</i>	3-66
Waldenstrom Protein <i>Scott R. Owens, MD</i>	3-72

SECTION 4 Appendix

Nonneoplastic

Acute Appendicitis <i>Laura W. Lamps, MD</i>	4-2
Granulomatous Appendicitis <i>Laura W. Lamps, MD</i>	4-6
Enterobius Vermicularis Appendicitis <i>Laura W. Lamps, MD</i>	4-8
Fibrous Obliteration <i>Scott R. Owens, MD</i>	4-10

Neoplastic

Serrated Polyps, Appendix <i>Scott R. Owens, MD</i>	4-12
--	------

Mucinous Cystic Neoplasms <i>Scott R. Owens, MD</i>	4-14	Clostridium difficile <i>Laura W. Lamps, MD</i>	5-78
Carcinoid Tumor, Appendix <i>Scott R. Owens, MD</i>	4-20	Enterohemorrhagic E. coli Infections <i>Laura W. Lamps, MD</i>	5-82
Goblet Cell Carcinoid/Mixed Adenocarcinoma-Carcinoid <i>Scott R. Owens, MD</i>	4-24	Spirochetosis <i>Laura W. Lamps, MD</i>	5-84
		Adenovirus <i>Laura W. Lamps, MD</i>	5-86
		Malakoplakia <i>Laura W. Lamps, MD</i>	5-88
		Histoplasma <i>Laura W. Lamps, MD</i>	5-90
		Cryptococcus <i>Laura W. Lamps, MD</i>	5-94
		Entamoeba histolytica <i>Laura W. Lamps, MD</i>	5-96
		Schistosomiasis <i>Laura W. Lamps, MD</i>	5-98

SECTION 5 Colon

Nonneoplastic

Hirschsprung Disease <i>Alexandros D. Polydorides, MD, PhD</i>	5-2
Colonic Duplications, Cysts, and Congenital Diverticula <i>Alexandros D. Polydorides, MD, PhD</i>	5-6
Motility Disorders <i>Scott R. Owens, MD</i>	5-8
Diverticular Disease <i>Sharon K. Bihlmeyer, MD</i>	5-10
Endometriosis <i>Sharon K. Bihlmeyer, MD</i>	5-14
Preparation Artifacts <i>Julianne K. Purdy, MD</i>	5-18
Melanosis Coli <i>Sharon K. Bihlmeyer, MD</i>	5-20
Ulcerative Colitis, Colon <i>Scott R. Owens, MD</i>	5-22
Crohn Disease <i>Alexandros D. Polydorides, MD, PhD</i>	5-30
Lymphocytic Colitis <i>Julianne K. Purdy, MD</i>	5-40
Collagenous Colitis <i>Julianne K. Purdy, MD</i>	5-44
Eosinophilic/Allergic Colitis <i>Julianne K. Purdy, MD</i>	5-48
Mastocytosis <i>Sharon K. Bihlmeyer, MD</i>	5-52
Diversion Colitis <i>Sharon K. Bihlmeyer, MD</i>	5-54
Diverticular Disease-related Colitis <i>Sharon K. Bihlmeyer, MD</i>	5-56
Solitary Rectal Ulcer Syndrome/Mucosal Prolapse <i>Julianne K. Purdy, MD</i>	5-60
Pneumatosis Coli <i>Sharon K. Bihlmeyer, MD</i>	5-62
Acute Infectious Colitis <i>Laura W. Lamps, MD</i>	5-66
Focal Active Colitis <i>Sharon K. Bihlmeyer, MD</i>	5-68
Campylobacter <i>Laura W. Lamps, MD</i>	5-70
Salmonella <i>Laura W. Lamps, MD</i>	5-72
Shigella <i>Laura W. Lamps, MD</i>	5-76

Neoplastic

Benign Fibroblastic Polyp/Perineurioma <i>Elizabeth A. Montgomery, MD</i>	5-100
Ganglioneuroma <i>Elizabeth A. Montgomery, MD</i>	5-102
Hyperplastic Polyps, Colon <i>Alexandros D. Polydorides, MD, PhD</i>	5-104
Sessile Serrated Adenoma <i>Alexandros D. Polydorides, MD, PhD</i>	5-108
Mixed Adenoma-Serrated Polyp <i>Alexandros D. Polydorides, MD, PhD</i>	5-112
Adenoma, Colon <i>Alexandros D. Polydorides, MD, PhD</i>	5-114
Adenoma with Pseudoinvasion <i>Alexandros D. Polydorides, MD, PhD</i>	5-120
Adenoma with Invasive Carcinoma <i>Alexandros D. Polydorides, MD, PhD</i>	5-122
Colorectal Adenocarcinoma <i>Joel K. Greenson, MD</i>	5-124
Familial Cancer Syndromes in Colorectal Carcinoma <i>Joel K. Greenson, MD</i>	5-132
Familial Adenomatous Polyposis <i>Alexandros D. Polydorides, MD, PhD</i>	5-134
Lynch Syndrome (Hereditary Nonpolyposis Colorectal Cancer Syndrome) <i>Joel K. Greenson, MD</i>	5-138
Inflammatory Bowel Disease-associated Neoplasia <i>Julianne K. Purdy, MD</i>	5-140
Carcinoid Tumor, Colon <i>Scott R. Owens, MD</i>	5-148

SECTION 6 Anus

Nonneoplastic

Hemorrhoids <i>Julianne K. Purdy, MD</i>	6-2
---	-----

Tailgut Cyst
Julianne K. Purdy, MD

6-4

Neoplastic

Condyloma, Anus
Scott R. Owens, MD

6-6

Anal Intraepithelial Neoplasia
Scott R. Owens, MD

6-8

Squamous Cell Carcinoma, Anus
Scott R. Owens, MD

6-10

Basal Cell Carcinoma
Scott R. Owens, MD

6-14

Paget Disease
Scott R. Owens, MD

6-16

Anal Duct Carcinoma
Scott R. Owens, MD

6-22

SECTION 7 Multiple Organ

Nonneoplastic

Cytomegalovirus
Laura W. Lamps, MD

7-2

Herpes Simplex Virus
Laura W. Lamps, MD

7-6

Nonsteroidal Anti-inflammatory Drug (NSAID)
Damage
Julianne K. Purdy, MD

7-8

Ischemia
Joel K. Greenson, MD

7-12

Vasculitis
Sharon K. Bihlmeyer, MD

7-16

Behcet Syndrome
Sharon K. Bihlmeyer, MD

7-22

Graft-vs.-Host Disease
Joel K. Greenson, MD

7-24

Mycophenolate Effect
Joel K. Greenson, MD

7-28

Radiation Effect
Joel K. Greenson, MD

7-30

Chemotherapy Effect
Joel K. Greenson, MD

7-32

Paclitaxel (Taxol) Effect
Elizabeth A. Montgomery, MD

7-34

Colchicine Effect
Elizabeth A. Montgomery, MD

7-36

Hamartomatous Polyps, Cowden Syndrome
Amitabh Srivastava, MD

7-38

Hamartomatous Polyps, Cronkhite-Canada
Amitabh Srivastava, MD

7-42

Hamartomatous Polyps, Juvenile
Amitabh Srivastava, MD

7-44

Hamartomatous Polyps, Peutz-Jeghers
Amitabh Srivastava, MD

7-48

Neoplastic

Leiomyoma
Elizabeth A. Montgomery, MD

7-52

Leiomyosarcoma
Elizabeth A. Montgomery, MD

7-54

Gastrointestinal Stromal Tumor
Elizabeth A. Montgomery, MD

7-56

Mesenteric Fibromatosis
Elizabeth A. Montgomery, MD

7-64

Inflammatory Fibroid Polyp
Elizabeth A. Montgomery, MD

7-68

Schwannoma
Elizabeth A. Montgomery, MD

7-72

Inflammatory Myofibroblastic Tumor
Elizabeth A. Montgomery, MD

7-74

Glomus Tumor
Elizabeth A. Montgomery, MD

7-78

Primary Melanoma
Scott R. Owens, MD

7-80

Metastatic Melanoma
Elizabeth A. Montgomery, MD

7-82