

ACCESS
TO ONLINE
IMAGE BANK
WITH QUIZ MODE
INCLUDED

BIOPSY INTERPRETATION SERIES

Biopsy Interpretation of the Thyroid



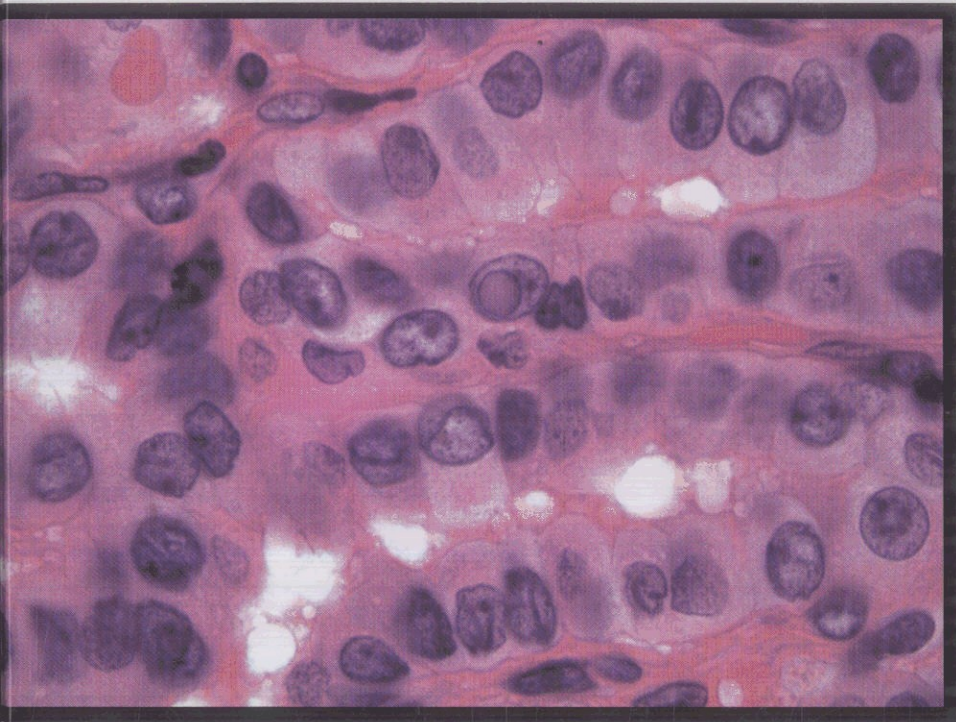

SCOTT L. BOERNER • SYLVIA L. ASA



Wolters Kluwer
Health

Lippincott
Williams & Wilkins

CONTENTS

<i>Preface</i>	vii
1. Introduction to Thyroid Pathology	1
2. The Normal Thyroid	3
3. Classification of Thyroid Pathology	9
4. Cytologic Approach to Diagnosis of Thyroid Pathology	13
5. Histologic Biopsy of Thyroid	38
6. Ancillary Tools in Thyroid Diagnosis	42
7. Cystic Lesions	47
8. Inflammatory and Lymphoid Lesions	56
9. Papillary Lesions	96
10. Follicular Lesions	152
11. Solid and Trabecular Lesions	182
12. Squamoid, Spindle, and Giant-cell Lesions	227
13. <i>Small Cell</i> Lesions	253
Appendix: Legends of Electronic Figures (E-Figures)	256
Parathyroid Pearls	See Website
Index	273