

CAMBRIDGE

Medicine

Illustrated Surgical Pathology

SERIES EDITOR: LAWRENCE WEISS

NERVOUS SYSTEM



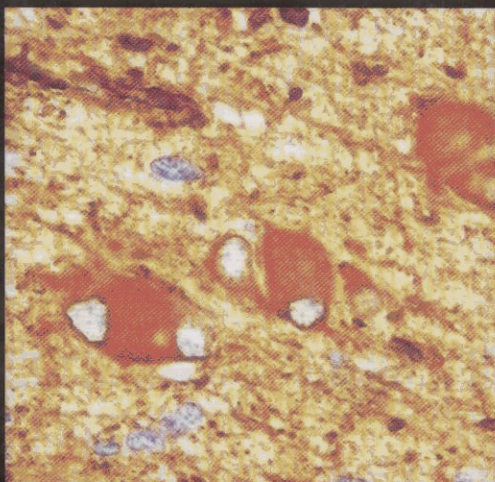

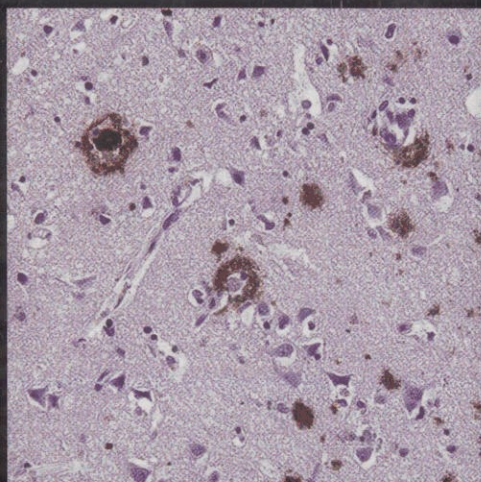

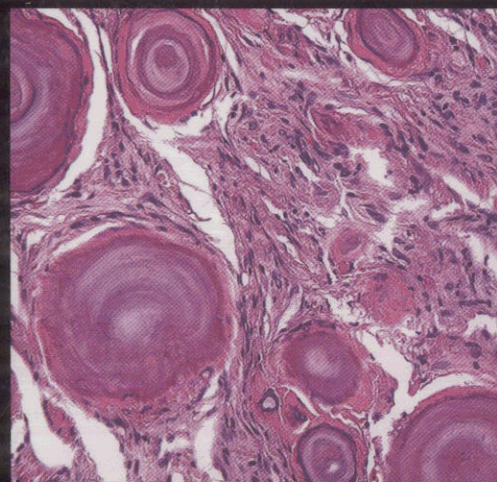

Hannes Vogel



CONTENTS

<i>Contributors</i>	xvii
<i>Preface</i>	xix
<i>Acknowledgments</i>	xxi
1 Normal Anatomy and Histology of the CNS	1
Anatomy	1
Histology	4
2 Intraoperative Consultation	20
Methodology	21
3 Brain Tumors	24
Brain Tumors – An Overview <i>with</i> <i>Jason Karamchandani and Hannes Vogel</i>	30
Brain Tumor Locations with Respect to Age	33
Grading Brain Tumors	34
NEUROEPITHELIAL	37
ASTROCYTIC TUMORS	37
WHO Grade I	40
<i>Pilocytic Astrocytoma</i>	40
<i>Subependymal Giant Cell Astrocytoma</i>	46
Brainstem Glioma	47
WHO Grade II	49
<i>Fibrillary Astrocytoma</i>	49
<i>Gemistocytic Astrocytoma</i>	52
<i>Protoplasmic Astrocytoma</i>	55
<i>Pilomyxoid Astrocytoma</i>	56
<i>Pleomorphic Xanthoastrocytoma</i>	58
WHO Grade III	59
<i>Anaplastic Astrocytoma</i>	59
WHO Grade IV	64
<i>Glioblastoma</i>	64
<i>Gliosarcoma</i>	70
<i>Gliomatosis Cerebri</i>	73
OLIGODENDROGLIAL AND MIXED OLIGOASTROCYTIC TUMORS	78
<i>Oligodendroglioma</i>	78

<i>Anaplastic Oligodendroglioma</i>	83
<i>Oligoastrocytoma</i>	86
<i>Anaplastic Oligoastrocytoma</i>	88
Molecular Testing in Oligodendroglial	
Tumors	90
NEURONAL AND MIXED NEURONAL–GLIAL TUMORS	92
WHO Grade I	93
<i>Desmoplastic Infantile Astrocytoma and Ganglioglioma</i>	93
<i>Dysembryoplastic Neuroepithelial Tumor</i>	93
<i>Ganglioglioma and Gangliocytoma</i>	97
<i>Dysplastic Gangliocytoma of the Cerebellum</i> (Lhermitte – Duclos Disease)	101
<i>Paranglioma</i>	105
<i>Papillary Glioneuronal Tumor</i>	106
<i>Rosette-Forming Glioneuronal Tumor of the</i> Fourth Ventricle	110
WHO Grade II	111
<i>Central Neurocytoma and Extraventricular Neurocytoma</i>	111
<i>Cerebellar Liponeurocytoma</i>	114
OTHER NEUROEPITHELIAL TUMORS	116
<i>Astroblastoma</i>	116
WHO Grade I	116
<i>Angiocentric Glioma</i>	116
WHO Grade II	117
<i>Chordoid Glioma of the Third Ventricle</i>	117
EPENDYMAL TUMORS	122
WHO Grade I	122
<i>Subependymoma</i>	122
<i>Myxopapillary Ependymoma</i>	124
WHO Grade II	127
<i>Ependymoma</i>	127
<i>Cellular Ependymoma</i>	133
<i>Papillary Ependymoma</i>	133
<i>Clear Cell Ependymoma</i>	133
<i>Tanycytic Ependymoma</i>	134
<i>Giant Cell Ependymoma</i>	137
WHO Grade III	139
<i>Anaplastic Ependymoma</i>	139
CHOROID PLEXUS TUMORS	142
WHO Grade I	143
<i>Choroid Plexus Papilloma</i>	143
WHO Grade II	146
<i>Atypical Choroid Plexus Papilloma</i>	146
WHO Grade III	149
<i>Choroid Plexus Carcinoma</i>	149

PINEAL PARENCHYMAL TUMORS	150
WHO Grade I	150
<i>Pineocytoma</i>	150
WHO Grade II or III	154
<i>Pineal Parenchymal Tumor of Intermediate Differentiation</i>	154
<i>Papillary Tumor of the Pineal Region</i>	155
WHO Grade IV	158
<i>Pineoblastoma</i>	158
EMBRYONAL TUMORS	160
Medulloblastoma	160
<i>Desmoplastic/Nodular Medulloblastoma</i>	162
<i>Medulloblastoma with Extensive Nodularity</i>	164
<i>Anaplastic Medulloblastoma</i>	164
<i>Large Cell Medulloblastoma</i>	165
CNS Primitive Neuroectodermal Tumor	167
Medulloepithelioma	169
Ependymoblastoma	171
Atypical Teratoid/Rhabdoid Tumor (AT/RT)	174
TUMORS OF CRANIAL AND PARASPINAL NERVES	180
Schwannoma	180
<i>Cellular Schwannoma</i>	186
<i>Plexiform Schwannoma</i>	186
<i>Melanotic Schwannoma</i>	186
Neurofibroma	188
<i>Plexiform Neurofibroma</i>	191
Perineurioma	192
Malignant Peripheral Nerve Sheath Tumor	195
Traumatic Neuroma	199
TUMORS OF THE MENINGES	201
MENINGIOMAS	201
WHO Grade I	204
<i>Meningothelial</i>	204
<i>Fibrous (Fibroblastic)</i>	205
<i>Transitional (Mixed)</i>	207
<i>Psammomatous</i>	208
<i>Angiomatous</i>	209
<i>Microcystic</i>	209
<i>Secretory</i>	209
<i>Lymphoplasmacyte-Rich</i>	211
<i>Metaplastic</i>	211
WHO Grade II	211
<i>Chordoid</i>	211
<i>Clear Cell</i>	213

<i>Atypical</i>	215
WHO Grade III	217
<i>Papillary</i>	217
<i>Rhabdoid</i>	218
<i>Anaplastic</i>	220
LYMPHOMAS AND HEMATOPOIETIC NEOPLASMS	222
Malignant Lymphomas	222
<i>B-Cell Lymphomas</i>	223
<i>T-Cell Lymphoma</i>	230
<i>Anaplastic Large Cell Lymphoma</i>	233
<i>Hodgkin Disease</i>	234
Rosai–Dorfman Disease	235
CNS Involvement by Leukemia	237
GERM CELL TUMORS	239
Germinoma	240
Embryonal Carcinoma	243
Yolk Sac Tumor (Endodermal Sinus Tumor)	243
Choriocarcinoma	247
Teratoma	247
<i>Mature</i>	247
<i>Immature</i>	248
Teratoma with Malignant Transformation	248
Mixed Germ Cell Tumor	248
NONNEOPLASTIC MASSES AND CYSTS	249
Amyloidoma (Primary Solitary Amyloidosis)	249
Nasal Glial Heterotopia (Nasal “Glioma”)	250
Hypothalamic Hamartoma	252
Cysts	253
<i>Arachnoid and Meningeal Cysts</i>	253
<i>Colloid Cyst of the Third Ventricle</i>	255
<i>Dermoid and Epidermoid Cysts</i>	255
<i>Neurenteric (Enterogenous) Cysts</i>	259
<i>Neuroepithelial Cysts</i>	259
<i>Ependymal Cyst</i>	259
<i>Pineal Cyst</i>	259
PATHOLOGY OF THE SELLAR REGION	
<i>with Mohanpal Dulai and Hannes Vogel</i>	262
Pituitary Adenomas	262
<i>Growth Hormone–Producing Adenoma</i>	268
<i>Prolactin–Producing Adenoma</i>	272
<i>Mixed Growth Hormone and Prolactin–Producing</i>	
<i>Adenomas</i>	276
<i>ACTH–Producing Adenoma</i>	278
<i>Gonadotropin–Producing Adenoma</i>	280
<i>Thyrotropin–Producing Adenoma</i>	281

<i>Plurihormonal Adenoma</i>	283
<i>Null Cell Adenoma</i>	284
<i>Atypical Pituitary Adenoma</i>	284
Pituitary Carcinoma	284
Pituitary Apoplexy	286
Gangliocytoma	286
Spindle-Cell Oncocytoma of the Adenohypophysis	287
Pituicytoma	289
Granular Cell Tumor of the Neurohypophysis	291
Craniopharyngioma	293
<i>Adamantinomatous Craniopharyngioma</i>	293
<i>Papillary Craniopharyngioma</i>	297
Rathke's Cleft Cyst	299
Lymphocytic Hypophysitis	300
Giant Cell Granulomatous Hypophysitis	302
Xanthogranuloma of the Sellar Region	303
Miscellaneous Lesions	303
METASTATIC NEOPLASMS OF THE CENTRAL	
NERVOUS SYSTEM <i>with Gregory Moes and Hannes Vogel</i>	309
SKULL AND PARASPINAL NEOPLASMS,	
NONNEOPLASTIC MASSES, AND MALFORMATIONS	318
Malignant Neoplasms	319
<i>Chordoma</i>	319
<i>Olfactory Neuroblastoma (Esthesioneuroblastoma)</i>	320
<i>Endolymphatic Sac Tumor</i>	324
Benign Masses	325
<i>Fibrous Dysplasia</i>	325
<i>Aneurysmal Bone Cyst</i>	326
<i>Calcifying Pseudoneoplasm of the Neuraxis</i>	330
<i>Crystal Arthropathy</i>	330
Hematoma	331
Herniated Nucleus Pulposus	332
Ligamentum Flavum Cysts	332
Spinal Dural Arteriovenous Fistula	333
Synovial Cyst	333
Malformations	333
<i>Meningocele and Myelomeningocele</i>	333
<i>Tethered Spinal Cord</i>	335
<i>Encephalocele</i>	335
CNS-RELATED SOFT TISSUE TUMORS	
<i>with Josef Zámečník and Hannes Vogel</i>	337
Adipose Tumors	337
<i>Intracranial and Spinal Lipomas</i>	337
<i>Angiolipoma</i>	338
<i>Liposarcoma</i>	339

<i>Hibernoma</i>	339
<i>Epidural Lipomatosis</i>	340
Fibrous Tumors	341
<i>Fibromatosis</i>	341
<i>Cranial Fasciitis</i>	341
<i>Solitary Fibrous Tumor</i>	344
<i>Inflammatory Myofibroblastic Tumor</i>	344
<i>Fibrosarcoma</i>	346
Fibrohistiocytic Tumors	348
<i>Malignant Fibrous Histiocytoma</i>	348
Myogenic Tumors	349
<i>Leiomyoma</i>	349
<i>Leiomyosarcoma</i>	350
<i>Rhabdomyosarcoma</i>	350
Cartilaginous Tumors	354
<i>Chondroma</i>	354
<i>Chondrosarcoma</i>	355
<i>Mesenchymal Chondrosarcoma</i>	356
Osseous Tumors	357
<i>Osteoma and Osteoid Osteoma</i>	357
<i>Osteosarcoma</i>	359
Vascular Tumors	361
<i>Hemangioma</i>	361
<i>Intravascular Papillary Endothelial Hyperplasia</i> <i>(Masson's Tumor)</i>	363
<i>Epithelioid Hemangioendothelioma</i>	364
<i>Angiosarcoma</i>	364
<i>Hemangioblastoma</i>	366
<i>Kaposi Sarcoma</i>	372
Other Neoplasms	372
<i>Ewing Sarcoma – Peripheral Primitive</i> <i>Neuroectodermal Tumor</i>	372
<i>Synovial Sarcoma</i>	373
Melanocytic Tumors	374
<i>Diffuse Melanocytosis and Melanomatosis</i>	374
<i>Melanocytoma</i>	374
<i>Malignant Melanoma</i>	376

4 Vascular and Hemorrhagic Lesions 385

Vascular Malformations	385
<i>Arteriovenous Malformation</i>	385
<i>Cavernous Malformation</i>	387
Cerebral Amyloid Angiopathy	388
Subdural Hemorrhage	388

Cerebral Infarctions	392
CADASIL	392
Vasculitis	396
5 Infections of the CNS	401
Bacterial Infections	402
<i>Abscess</i>	402
<i>Tuberculosis</i>	404
<i>Neurosyphilis</i>	407
<i>Lyme Disease</i>	408
<i>Cat Scratch Disease</i>	408
<i>Whipple's Disease</i>	408
Viral Infections	409
<i>Herpes Simplex Encephalitis</i>	409
<i>Progressive Multifocal Leukoencephalopathy</i>	411
<i>Subacute Sclerosing Panencephalitis</i>	414
<i>HIV and AIDS</i>	414
Fungal Infections	416
<i>Aspergillosis</i>	416
<i>Blastomycosis</i>	418
<i>Coccidiomycosis</i>	418
<i>Candidiasis</i>	418
<i>Mucormycosis</i>	420
<i>Cryptococcosis</i>	420
Protozoal Infections	422
<i>Amebiasis</i>	422
<i>Toxoplasmosis</i>	423
<i>Cerebral Malaria</i>	426
Helminthic Infections	426
<i>Cysticercosis</i>	426
<i>Echinococcal Cyst</i>	427
Prion Diseases	430
<i>Protocol and Procedure: Surgical Specimens</i>	434
6 Inflammatory Diseases	438
Demyelinating Diseases	439
<i>Multiple Sclerosis</i>	439
Neurosarcoidosis	446
Langerhans Cell Histiocytosis	448
Rasmussen's Encephalitis	451
Erdheim–Chester Disease	452
Rosai–Dorfman Disease (Sinus Histiocytosis with Massive Lymphadenopathy)	452
Plasma Cell Granuloma	453
Radiation Injury	453

7 Surgical Neuropathology of Epilepsy with	
<i>Josef Zámečník and Hannes Vogel</i>	457
Temporal Lobe Epilepsy	458
TLE with HS: Mesial Temporal Lobe Epilepsy	458
TLE without HS: Lateral Temporal Lobe Epilepsy	460
Malformative Lesions	461
Focal Cortical Dysplasia	461
Tuberous Sclerosis	467
Hemimegalencephaly	473
8 Cytopathology of Cerebrospinal Fluid with	
<i>Gregory Moes and Hannes Vogel</i>	477
Clinical Indications	477
Specimen Preparation (Cytopreparation)	477
Normal and Reactive Cellular Constituents Seen in	
CSF Cytology	478
Tumor Diagnosis in CSF Specimens	481
Hematolymphoid Malignancies	485
Germ Cell Malignancies	488
Primary Tumors of the CNS	488
Reactive Conditions: Inflammation and Infection	489
Infections	490
<i>Index</i>	493