ACCESS
TO ONLINE
IMAGE BANK
WITH QUIZ MODE
INCLUDED

BIOPSY INTERPRETATION SERIES

Biopsy Interpretation of the Skin:

Primary Non-Lymphoid Cutaneous Neoplasia



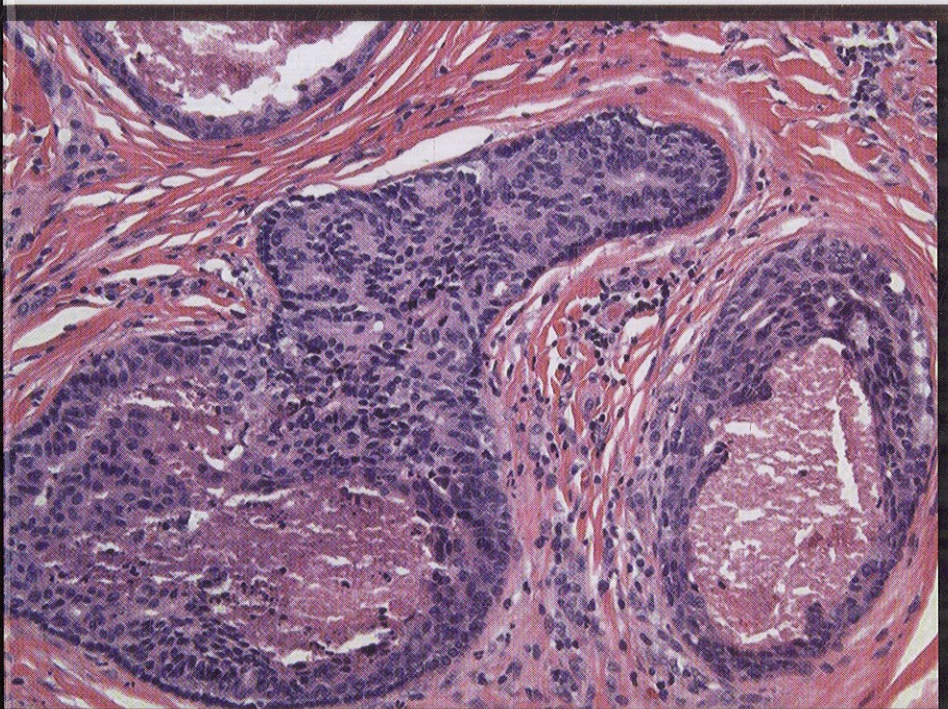

A. NEIL CROWSON • CYNTHIA MAGRO,
MARTIN C. MIHM, JR.



Wolters Kluwer
Health

Lippincott
Williams & Wilkins

CONTENTS

Preface	vi
Contributors	vii
1 How and When to Biopsy the Skin	1
<i>Raymond L. Cornelison and Phoebe Rich</i>	
2 Benign Melanocytic Proliferations and Precursor Lesions to Melanoma	7
<i>Cynthia M. Magro, A. Neil Crowson, and Martin C. Mihm</i>	
3 Melanoma: Classic Subtypes	84
<i>A. Neil Crowson, Cynthia M. Magro and Martin C. Mihm</i>	
4 Histological and Phenotypic Variants of Melanoma and of the Borderline Melanocytic Tumor	117
<i>Cynthia M. Magro, A. Neil Crowson, and Martin C. Mihm</i>	
5 Prognosticators of Melanoma, the Melanoma Report, and the Sentinel Lymph Node	170
<i>A. Neil Crowson, Cynthia M. Magro, and Martin C. Mihm</i>	
6 Basal Cell Carcinoma: Clinical Features, Histology, and Biology	199
<i>A. Neil Crowson</i>	
7 Squamous Cell Carcinoma and Its Precursors	235
<i>Martin C. Mihm, Cynthia M. Magro, Carlos N. Prieto-Granada, and A. Neil Crowson</i>	
8 Benign Adnexal Neoplasms	269
<i>A. Neil Crowson, Cynthia M. Magro, and Martin C. Mihm</i>	
9 Malignant Adnexal Neoplasms	325
<i>A. Neil Crowson, Cynthia M. Magro, and Martin C. Mihm</i>	
10 Soft Tissue Neoplasms of the Skin and Superficial Subcutis	382
<i>Henry D. Haskell, Cynthia M. Magro, and A. Neil Crowson</i>	
11 Medicolegal Aspects of Neoplastic Dermatology	430
<i>A. Neil Crowson</i>	
Index	443