

INTERNATIONAL EDITION

Not authorised for sale in North America and the Caribbean

7th Edition

Rohen ■ Yokochi ■ Lütjen-Drecoll

# Color Atlas of Anatomy



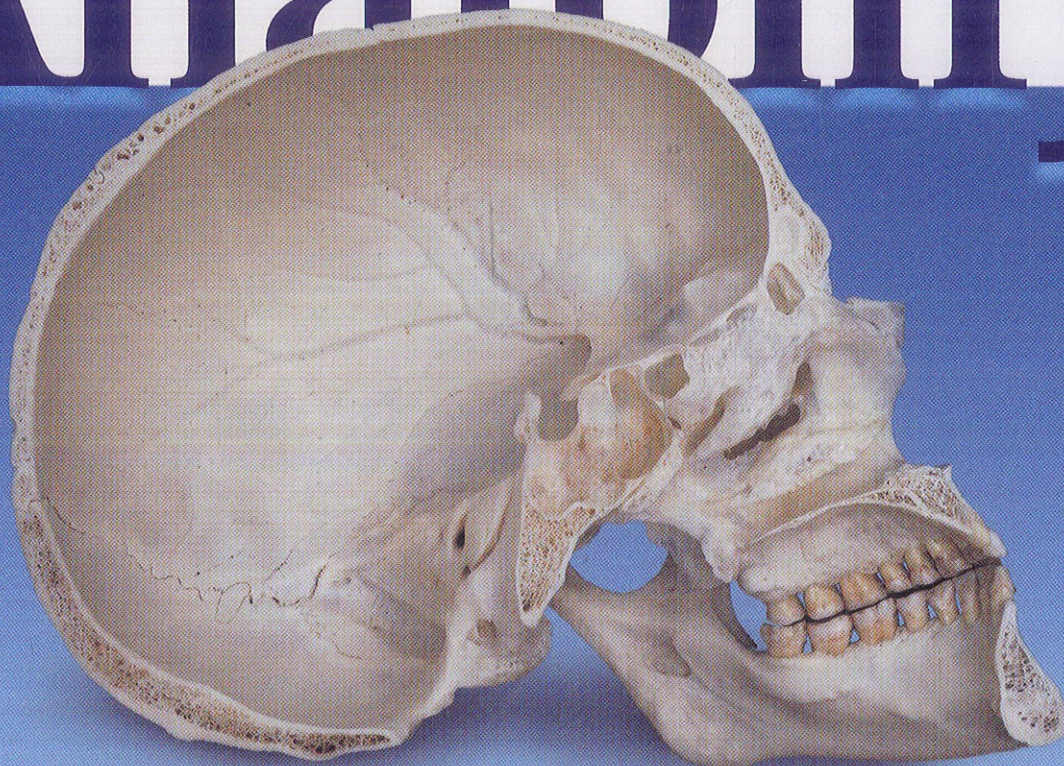

**A Photographic Study  
of the Human Body**



Wolters Kluwer | Lippincott Williams & Wilkins  
Health

thePoint

# Contents



## 1 General Anatomy 1

Architectural Principles of the Human Body	1
Position of the Inner Organs, Palpable Points, and Regional Lines	2
Planes and Directions of the Body	4
<b>Osteology</b>	6
Skeleton of the Human Body	6
Bone Structure	8
Ossification of the Bones	9
<b>Arthrology</b>	10
Types of Joints	10
Architecture of the Joint	12
<b>Myology</b>	13
Shapes of Muscles	13
Structure of the Muscular System	14
<b>Comparative Imaging of Skeletal and Muscular Structures in MRI and X-Ray</b>	15
<b>Organization of the Circulatory System</b>	16
<b>Organization of the Lymphatic System</b>	17
<b>Organization of the Nervous System</b>	18



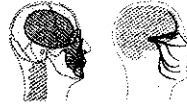

## 2 Head and Neck 19

<b>2.1 Skull and Muscles of the Head</b>	19
<b>Bones of the Skull</b>	20
<b>Disarticulated Skull I</b>	24
Sphenoidal and Occipital Bones	24
Temporal Bone	26
Frontal Bone	28
<b>Calvaria</b>	29
<b>Base of the Skull</b>	30
<b>Skull of the Newborn</b>	35
<b>Median Sections through the Skull</b>	36
<b>Disarticulated Skull II</b>	38
Ethmoidal Bone	38
Ethmoidal and Palatine Bones	39
Palatine Bone and Maxilla	40
Sphenoidal, Ethmoidal, and Palatine Bones	43
Maxilla, Zygomatic Bone, and Bony Palate	45
Pterygopalatine Fossa and Orbit	46
Orbit, and Nasal and Lacrimal Bones	47
<b>Bones of the Nasal Cavity</b>	48
<b>Septum and Cartilages of the Nose</b>	49
<b>Maxilla and Mandible with Teeth</b>	50
<b>Deciduous and Permanent Teeth</b>	51
<b>Mandible and Dental Arch</b>	52
<b>Ligaments of the Temporomandibular Joint</b>	53
<b>Temporomandibular Joint</b>	54
<b>Temporomandibular Joint and Masticatory Muscles</b>	55
<b>Masticatory Muscles</b>	56
Temporalis and Masseter Muscles	56
Pterygoid Muscles	57
<b>Facial Muscles</b>	58
<b>Supra- and Infrahyoid Muscles</b>	60
<b>Section through the Cavities of the Head</b>	62
<b>Maxillary Artery</b>	63
<b>2.2 Cranial Nerves</b>	64
<b>Brain and Cranial Nerves</b>	64
Trigeminal Nerve	68
Facial Nerve	70
Connection with the Brain Stem	71
Nerves of the Orbit	72
Base of the Skull with Cranial Nerves	74
<b>Regions of the Head</b>	76
Lateral Region	76
Retromandibular Region	80
Para- and Retropharyngeal Regions	83



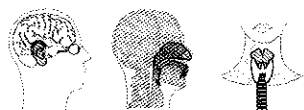

## 2 Head and Neck

<b>2.3 Brain and Sensory Organs</b> _____	84	<b>2.4 Oral and Nasal Cavities</b> _____	143
<b>Position of Brain and Great Sensory Organs</b> _____	84	<b>Position of Oral and Nasal Cavities</b> _____	143
<b>Scalp and Meninges</b> _____	85	<b>Nasal Cavity</b> _____	144
<b>Meninges</b> _____	86	Paranasal Sinuses _____	144
Dura Mater and Dural Venous Sinuses _____	86	Nerves and Arteries _____	146
Dura Mater _____	88	<b>Sections through the Nasal and Oral Cavities</b> _____	148
Pia Mater and Arachnoid _____	89	<b>Oral Cavity</b> _____	150
<b>Brain</b> _____	90	Muscles _____	150
Median Sections _____	90	Submandibular Triangle _____	152
Arteries and Veins _____	92	Salivary Glands _____	153
Arteries _____	93		
Arteries and the Arterial Circle of Willis _____	98		
Cerebrum _____	99		
Cerebellum _____	102	<b>2.5 Neck and Organs of the Neck</b> _____	154
Dissections _____	104	<b>Organization and Regions of the Neck</b> _____	154
Limbic System _____	107	<b>Muscles of the Neck</b> _____	156
Hypothalamus _____	108	<b>Larynx</b> _____	158
Subcortical Nuclei _____	109	Cartilages and Hyoid Bone _____	158
Ventricular System _____	112	Muscles _____	160
Brain Stem _____	114	Vocal Ligament _____	161
Coronal and Cross Sections _____	116	Nerves _____	162
Horizontal Sections _____	118	<b>Larynx and Oral Cavity</b> _____	163
<b>Auditory and Vestibular Apparatus</b> _____	122	<b>Pharynx</b> _____	164
Temporal Bone _____	125	Muscles _____	166
Middle Ear _____	126	<b>Vessels of the Head and Neck</b> _____	168
Auditory Ossicles _____	128	Arteries _____	168
Internal Ear _____	129	Arteries and Veins _____	170
Auditory Pathway and Areas _____	131	Veins _____	171
<b>Visual Apparatus and Orbit</b> _____	132	Lymph Vessels and Nodes _____	172
Eyeball _____	133	<b>Regions of the Neck</b> _____	174
Vessels of the Eye _____	134	Anterior Region _____	174
Extra-ocular Muscles _____	135	Lateral Region _____	178
Visual Pathway and Areas _____	137	<b>Cervical and Brachial Plexuses</b> _____	186
Layers of the Orbit _____	140		
Lacrimal Apparatus and Lids _____	142		



### 3 Trunk

187

<b>Segmental Structure of the Trunk</b> .....	187
<b>Skeleton</b> .....	188
<b>Vertebrae</b> .....	190
<b>Vertebral Column and Thorax</b> .....	192
Vertebral Joints .....	195
Costovertebral Joints and Intercostal Muscles .....	196
Costovertebral Joints .....	197
Ligaments .....	198
Joints Connecting to the Head .....	200
Vertebral Column of the Neck .....	203
<b>Surface Anatomy of the Anterior Body</b> .....	204
Female .....	204
Male .....	205
<b>Thoracic Wall</b> .....	206
<b>Thoracic and Abdominal Walls</b> .....	209
Vessels and Nerves .....	214
<b>Inguinal Region</b> .....	217
Male .....	217
Female .....	220
<b>Back</b> .....	221
Muscles .....	221
Nerves .....	226
<b>Vertebral Canal and Spinal Cord</b> .....	230
<b>Nuchal Region</b> .....	234



### 4 Thoracic Organs

243

<b>Position of the Thoracic Organs</b> .....	243
<b>Respiratory System</b> .....	246
Bronchial Tree .....	246
Projections of Lungs and Pleura .....	248
Lungs .....	249
Bronchopulmonary Segments .....	250
<b>Heart</b> .....	252
Myocardium .....	257
Valves .....	258
Function .....	260
Conducting System .....	261
Arteries and Veins .....	262
<b>Regional Anatomy of the Thoracic Organs</b> .....	264
Thymus .....	266
Heart .....	268
Pericardium .....	272
Epicardium .....	273
<b>Posterior Mediastinum</b> .....	274
Mediastinal Organs .....	274
<b>Posterior and Superior Mediastinum</b> .....	281
Mediastinal Organs .....	281
<b>Diaphragm</b> .....	282
<b>Coronal Sections through the Thorax</b> .....	284
<b>Horizontal Sections through the Thorax</b> .....	286
<b>Fetal Circulatory System</b> .....	288
<b>Mammary Gland</b> .....	290



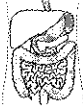

## 5 Abdominal Organs 291

<b>Position of the Abdominal Organs</b> _____	291
<b>Anterior Abdominal Wall</b> _____	293
<b>Stomach</b> _____	294
<b>Pancreas and Bile Ducts</b> _____	296
<b>Liver</b> _____	298
<b>Spleen</b> _____	300
<b>Upper Abdominal Organs</b> _____	301
<b>Vessels of the Abdominal Organs</b> _____	302
Superior Mesenteric Vessels _____	302
Portal Circulation _____	303
Superior Mesenteric Artery _____	304
Inferior Mesenteric Artery _____	305
<b>Dissection of the Abdominal Organs</b> _____	306
Mesenteric Arteries _____	308
Mesentery _____	310
Upper Abdominal Organs _____	311
<b>Posterior Abdominal Wall</b> _____	316
Pancreas and Bile Ducts _____	316
Duodenum, Pancreas, and Spleen _____	317
Root of the Mesentery and Peritoneal Recesses _____	318
<b>Horizontal Sections through the Abdominal Cavity</b> _____	320
<b>Midsagittal Sections through the Abdominal Cavity</b> _____	322



## 6 Retroperitoneal Organs 323

<b>Position of the Urinary Organs</b> _____	323
<b>Sections through the Retroperitoneal Region</b> _____	325
<b>Kidney</b> _____	326
Arteries _____	328
Arteries and Veins _____	329
<b>Retroperitoneal Region</b> _____	330
Urinary System _____	330
Lymph Vessels and Nodes _____	332
Vessels and Nerves _____	333
Autonomic Nervous System _____	334
<b>Male Urogenital System</b> _____	336
<b>Male Genital Organs (isolated)</b> _____	337
<b>Male External Genital Organs</b> _____	340
Penis _____	342
<b>Male Internal Genital Organs</b> _____	343
Testis and Epididymis _____	343
Accessory Glands _____	344
<b>Pelvic Cavity in the Male</b> _____	345
Coronal Sections _____	345
Vessels of the Pelvic Organs _____	346
Abdominal Aorta _____	348
Vessels and Nerves of the Pelvic Organs _____	349
<b>Urogenital and Pelvic Diaphragms in the Male</b> _____	350
<b>Female Urogenital System</b> _____	354
<b>Female Genital Organs (isolated)</b> _____	356
<b>Female Internal Genital Organs</b> _____	358
Uterus and Related Organs _____	359
Arteries and Lymph Vessels _____	360
<b>Female External Genital Organs</b> _____	361
<b>Urogenital Diaphragm</b> _____	
<b>and External Genital Organs in the Female</b> _____	363
<b>Pelvic Cavity in the Female</b> _____	366
Coronal and Horizontal Sections _____	367



## 7 Upper Limb

368

Skeleton of the Shoulder Girdle and Thorax	368
Scapula	371
Skeleton of the Shoulder Girdle and Humerus	372
Humerus	373
Skeleton of the Forearm	374
Skeleton of the Forearm and Hand	375
Skeleton of the Hand	376
Joints and Ligaments of the Shoulder	378
Ligaments of the Elbow Joint	379
Ligaments of the Hand and Wrist	380
Muscles of the Shoulder and Arm	382
Dorsal Muscles	382
Pectoral Muscles	384
Muscles of the Arm	386
Muscles of the Forearm and Hand	388
Flexor Muscles	388
Extensor Muscles	392
Muscles of the Hand	394
Arteries	396
Veins	398
Nerves	399
Surface Anatomy of the Upper Limb	401
Posterior and Lateral Aspects	401
Anterior Aspect	402
Neck and Shoulder	403
Shoulder	404
Posterior Region	404
Anterior Region	406
Shoulder and Arm	408
Axillary Region	410
Brachial Plexus	413
Arm	414
Cubital Region	416
Forearm and Hand	420
Posterior Region	420
Anterior Region	422
Hand	424
Posterior Region	424
Anterior Region	426
Sections through the Upper Limb	430



## 8 Lower Limb

432

Skeleton of the Pelvic Girdle and Lower Limb	432
Bones of the Pelvis	433
Skeleton of the Pelvis	435
Bones of the Hip Joint	438
Femur	439
Skeleton of the Leg	440
Bones of the Knee Joint	441
Skeleton of the Foot	442
Ligaments of the Pelvis and Hip Joint	444
Knee Joint	446
Ligaments of the Knee Joint	447
Joints of the Ankle	449
Ligaments of the Foot	450
Muscles of the Thigh	452
Adductor Muscles	452
Gluteal Muscles	454
Flexor Muscles	455
Muscles of the Leg	457
Flexor Muscles	457
Muscles of the Leg and Foot	458
Deep Flexor Muscles	460
Extensor Muscles	462
Muscles of the Foot	463
Arteries	466
Veins	468
Nerves	470
Lumbosacral Plexus	471
Lumbar Part of the Vertebral Canal and Spinal Cord	472
Spinal Cord with Intercostal Nerves	474
Spinal Cord and Lumbar Plexus	475
Surface Anatomy of the Lower Limb	476
Posterior Aspect	476
Anterior Aspect	477
Thigh	478
Anterior Region	478
Gluteal Region	482
Thigh	484
Posterior Region	484
Knee and Popliteal Fossa	486
Crural Region	489
Crural Region and Foot	492
Coronal Sections through the Foot	495
Sections through the Lower Limb	496
Foot	498
Posterior Region	498
Anterior Region	500