Duane E. Haines

NEUROANATOMY

AN ATLAS OF
STRUCTURES, SECTIONS,
AND SYSTEMS



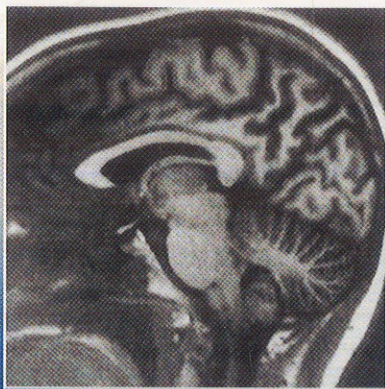

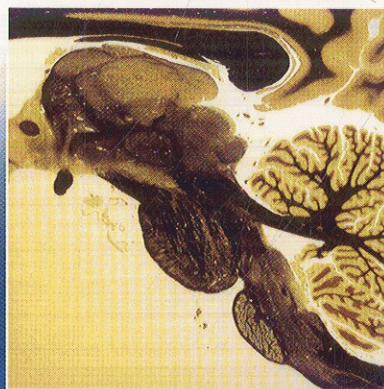

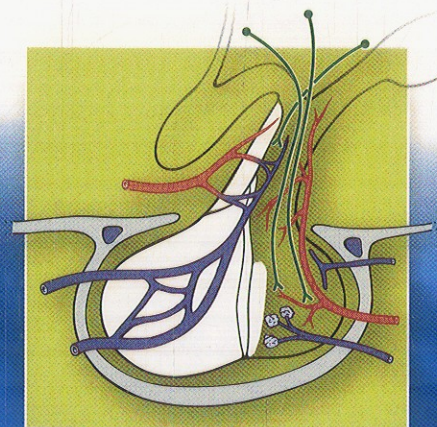

8th Edition



Wolters Kluwer | Lippincott Williams & Wilkins
Health

Table of Contents

Preface to the Eighth Editionv

Acknowledgmentsvii

1
Introduction and Reader's Guide 1
Including Rationale for Labels and Abbreviations

2
External Morphology of the Central Nervous System.....9
The Spinal Cord: Gross Views and Vasculature10
The Brain: Lobes, Principle Brodmann Areas, Sensory-Motor Somatotopy 13
The Brain: Gross Views, Vasculature, and MRI16
The Cerebellum: Gross Views and MRI36
The Insula: Gross View, Vasculature, and MRI38
Fetal Posterior Cerebral Artery, Aberrant Anterior Cerebral Artery40

3
Cranial Nerves41
Synopsis of Cranial Nerves.....42
Cranial Nerves in MRI.....44
Deficits of Eye Movements in the Horizontal Plane51
Cranial Nerve Deficits in Representative Brainstem Lesions52
Cranial Nerve Cross-Reference.....53

4
Meninges, Cisterns, Ventricles, and Related Hemorrhages55
The Meninges and Meningeal and Brain Hemorrhages56
Meningitis58
Epidural and Subdural Hemorrhage60
Cisterns and Subarachnoid Hemorrhage62
Meningioma64
Ventricles and Hemorrhage into the Ventricles66
The Choroid Plexus: Locations, Blood Supply, Tumors70
Hemorrhage into the Brain: Intracerebral hemorrhage72

Internal Morphology of the Brain in Unstained Slices and MRI	73
Part I: Brain Slices in the Coronal Plane Correlated with MRI.....	73
Part II: Brain Slices in the Axial Plane Correlated with MRI.....	83

Internal Morphology of the Spinal Cord and Brain in Stained Sections	93
The Spinal Cord with CT and MRI.....	94
Arterial Patterns within the Spinal Cord with Vascular Syndromes	104
The Degenerated Corticospinal Tract.....	106
The Medulla Oblongata with MRI and CT.....	108
Arterial Patterns within the Medulla Oblongata with Vascular Syndromes.....	120
The Cerebellar Nuclei	122
The Pons with MRI and CT.....	126
Arterial Patterns within the Pons with Vascular Syndromes	134
The Midbrain with MRI and CT	136
Arterial Patterns within the Midbrain with Vascular Syndromes	146
The Diencephalon and Basal Nuclei with MRI.....	148
Arterial Patterns within the Forebrain with Vascular Syndromes.....	168

Internal Morphology of the Brain in Stained Sections: Axial-Sagittal Correlations with MRI	171
Axial-Sagittal Correlations	172

Synopsis of Functional Components, Tracts, Pathways, and Systems: Examples in Anatomical and Clinical Orientation	183
Components of Cranial and Spinal Nerves	184
Orientation.....	186
Sensory Pathways	188
Motor Pathways	206
Cranial Nerves	222
Spinal and Cranial Nerve Reflexes	230
Cerebellum and Basal Nuclei	238
Optic, Auditory, and Vestibular Systems.....	258
Internal Capsule and Thalamocortical Connections.....	272
Limbic System: Hippocampus and Amygdala.....	276
Hypothalamus and Pituitary	284

9

Anatomical–Clinical Correlations: Cerebral Angiogram, MRA, and MRV	293
Cerebral Angiogram, MRA, and MRV	294
Overview of Vertebral and Carotid Arteries	305

10

Q&As: A Sampling of Study and Review Questions, Many in the USMLE Style, All with Explained Answers	307
--	-----

Sources and Suggested Readings.....See online Interactive Atlas

Index.....	319
------------	-----