Klaus-Dieter Budras • Patrick H. McCarthy
Wolfgang Fricke • Renate Richter

Anatomy of the Dog

An Illustrated Text

Fourth Edition



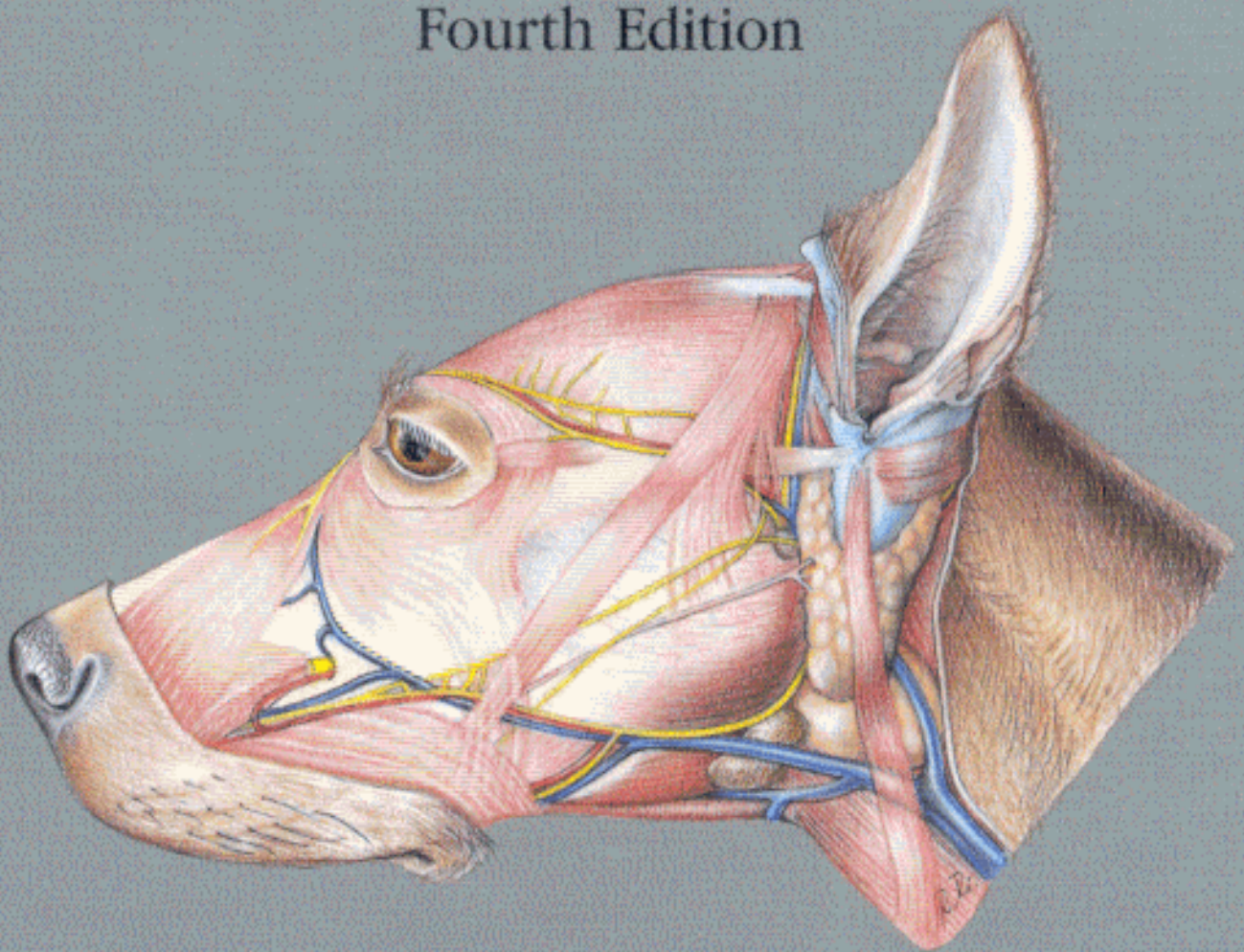

with Aaron Horowitz and Rolf Berg

schlütersche

Chapter 1: Surface of the Body and Axial Skeleton	
1. Division of the animal body	2
2. Skin (common integument)	4
3. Cutaneous glands, modifications of the skin, digital end-organs	6
4. Vertebral column and thorax	8
5. Articulations of the vertebral column and of the thorax; atlanto-occipital joint and atlanto-axial joints (A. WÜNSCHE and K.-D. BUDRAS)	10
Chapter 2: Neck and Chest Region (Cervical and Thoracic Region)	
1. Cutaneous muscles and cutaneous nerves of the neck and thoracic wall	12
2. Dorsal extrinsic limb muscles	12
3. Ventral extrinsic limb muscles	14
4. Nerves, vessels, and visceral organs of the neck	14
Chapter 3: Thoracic Limb	
1. The skeleton of the thoracic limb	16
2. Medial veins of the thoracic limb; medial shoulder and arm muscles and their nerve supply	18
3. Lateral veins of the thoracic limb; lateral shoulder and arm muscles and their nerve supply	20
4. Antebrachial (forearm) muscles and their nerve supply	22
5. Vessels and nerves of the thoracic limb	24
6. Synovial structures of the thoracic limb (A. WÜNSCHE and K.-D. BUDRAS)	26
Chapter 4: Thoracic and Abdominal Wall	
1. Muscles of the vertebral column, nuchal ligament and lumbar cutaneous nerves	28
2. Respiratory muscles	30
3. Body wall, prepuce, and mammary glands (<i>Mammæ</i>)	32
4. Abdominal muscles, rectus sheath, prepubic tendon	34
5. Inguinal region, inguinal space (inguinal canal), neuromuscular and vascular lacunae	36
Chapter 5: Thoracic Cavity	
1. Lungs, tracheal bifurcation and bronchi	38
2. Blood vessels, nerves, and lymphatic system of the lungs; aortic arch; lymph nodes of the thoracic cavity, thymus	40
3. Thoracic cavity, pleura, and veins of the thoracic cavity	42
4. Heart, surface of the heart, heart wall and relationships in the interior of the heart	44
5. Heart, coronary vessels, heart valves, cardiac conduction system	46
6. Autonomic nervous system	48
Chapter 6: Abdominal Cavity	
1. Topography of the abdominal organs and relationships of the peritoneum	50
2. Peritoneal cavity, lymph nodes of stomach and intestine, <i>cisterna chyli</i> and spleen	52
3. Stomach and small intestine, pancreas	54
4. Large intestine, blood vessels of stomach and intestine	56
5. Liver and gall bladder	58
6. Autonomic nervous system, abdominal aorta, caudal vena cava, sublumbar muscles and the lumbar plexus	60
Chapter 7: Urinary and Genital Organs, Pelvis	
1. Urinary organs	62
2. Urinary bladder and peritoneal relationships of the genital organs	64
3. Female genital organs	66
4. Male genital organs, lymphatic system of the lumbar and pelvic regions	68
5. Arteries, veins and nerves of the pelvic cavity, adrenal glands	70
6. Pelvic diaphragm, ischiorectal fossa; associated arteries, veins and nerves	72
7. Smooth muscle of the pelvic diaphragm and the bony pelvic girdle	74
Chapter 8: Pelvic Limb	
1. The skeleton of the pelvic limb	76
2. Muscles of the hip joint and their nerve supply	78
3. The medial saphenous vein, obturator nerve, femoral nerve, medial thigh muscles, femoral space (femoral canal)	80
4. The lateral saphenous vein, common peroneal nerve and tibial nerve; crural (leg) muscles and popliteus muscle	82
5. Arteries and accompanying vessels and nerves of the pelvic limb	84
6. Synovial structures of the pelvic limb (S. REESE and K.-D. BUDRAS)	86
Chapter 9: Head	
1. Skull, including the hyoid apparatus	88
2. Skull, paranasal sinuses	90
3. Lymphatic system, superficial veins of the head, facial nerve (VII)	92
4. Facial muscles and mandibular muscles	94
5. Internal (deep) muscles of mastication, trigeminal nerve (V), mandibular nerve (V3), maxillary nerve (V2)	96
6. Lacrimal apparatus, optic nerve (II), ophthalmic nerve (V1), nerves and muscles of the eye, and external nose	98
7. Nose, larynx, oral cavity and pharynx	100
8. Pharyngeal muscles, cranial nerves of the vagus group (IX, X, XI), autonomic nervous system of the head, arteries of the head, external acoustic meatus	102
9. Tongue, lingual muscles, hypoglossal nerve (XII), salivary glands, and dentition	104
10. Joints of the head (S. REESE and K.-D. BUDRAS)	106
Chapter 10: Central Nervous System	
1. Spinal cord and meninges	108
2. Brain (<i>Encephalon</i>) and its meningeal coverings	110
3. Cerebrum (<i>Telencephalon</i>), brain stem and limbic system	112
4. Rhinencephalon, sites of egression of the cranial nerves, arterial supply of the brain	114
5. Cerebral veins, sinuses of the dura mater, cerebral ventricles and choroid plexuses	116

Chapter 11: Sense organs

1. The eye (P. SIMOENS and K.-D. BUDRAS)	118
2. The ear (H. KÖNIG and K.-D. BUDRAS)	120
3. Olfactory and gustatory (chemical) senses; superficial, deep, and visceral sensibility	122

Tables, Special Anatomy

1. Myology	124
2. Lymphology	134
3. Cranial nerves	136

General Anatomy

1. Osteology: membranous and chondral ossification; growth of bones in length and diameter	138
2. Osteology: structure and form of bone and cartilage	140
3. Arthrology: the connections of bones and the form of joints	142
4. Myology: general myology	144
5. Myology: skeletal musculature and its accessory structures	146
6. Nervous system	148
7. Endocrine system	150
8. Cardiovascular system	152
9. Lymphatic system (H.-G. LIEBICH and K.-D. BUDRAS)	154
10. Glands, mucous membranes, and serous membranes	156

Introduction to the physics of radiographic and ultrasound diagnostic techniques (C. POULSEN NAUTRUP)	158
---	-----

Contributions to Clinical and Functional Anatomy	174
--	-----

References	207
------------	-----

Index	209
-------	-----