

John Nolte • Jay B. Angevine, Jr.

THE
HUMAN BRAIN
in Photographs and Diagrams



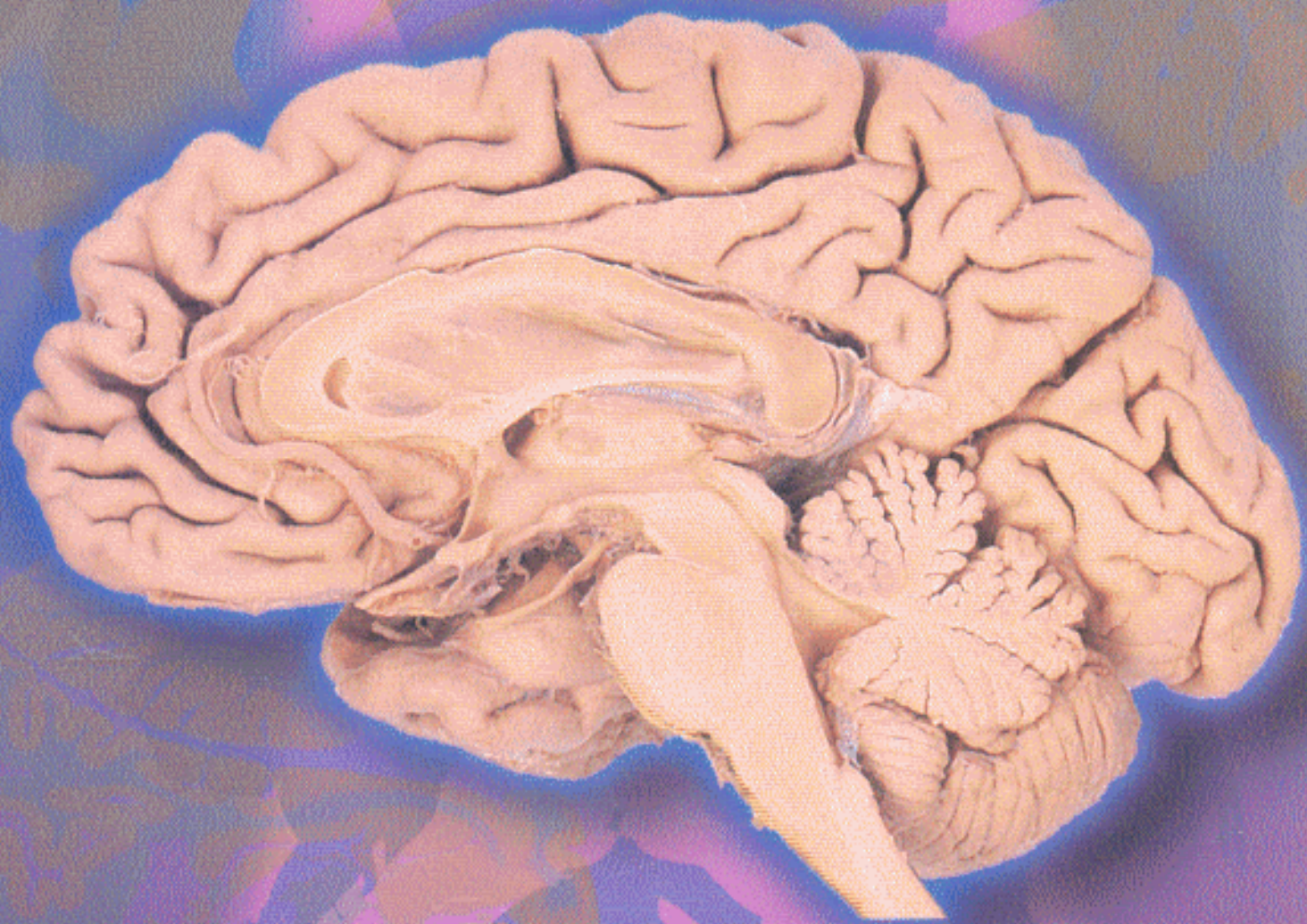

Second Edition

c o n t e n t s

- 1 External Anatomy of the Brain**
 - Introduction, 1
 - Lateral and superior surfaces, 2
 - Inferior surface, 6
 - Medial and inferior surfaces, 8
 - Brainstem, 12
 - 2 Transverse Sections of the Spinal Cord**
 - Introduction, 17
 - Guided tour, 18
 - Enlargements of T10 and C8, 20
 - 3 Transverse Sections of the Brainstem**
 - Introduction, 23
 - Guided tour, 26
 - Enlargements of selected levels, 29
 - 4 Building a Brain: Three-Dimensional Reconstructions, 37**
 - 5 Coronal Sections**
 - Introduction, 41
 - Guided tour, 42
 - Enlargements of selected levels, 48
 - 6 Horizontal Sections**
 - Introduction, 67
 - Guided tour, 68
 - Enlargements of selected levels, 74
 - 7 Sagittal Sections**
 - Introduction, 89
 - Guided tour, 90
 - Enlargements of selected levels, 94
 - 8 Functional Systems**
 - Detailed contents, 107
 - Long tracts of the spinal cord and brainstem, 108
 - Sensory systems of the brainstem and forebrain, 114
 - Cranial nerve motor nuclei, 126
 - Visceral afferents and efferents, 128
 - Basal ganglia, 130
 - Cerebellum, 135
 - Thalamus and cerebral cortex, 144
 - Limbic system, 150
 - Chemically coded neuronal systems, 158
 - 9 Clinical Imaging**
 - Introduction, 163
 - X-ray computed tomography (CT), 164
 - Magnetic resonance imaging (MRI), 169
 - Angiography, 179
- Glossary, 189**
- Index, 205**