RICHARD S. SNELL

CLINICAL NEUROANATOMY

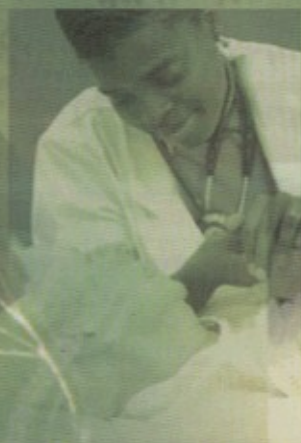

edition

6



LIPPINCOTT WILLIAMS & WILKINS



CONTENTS

	Preface	vii
	Acknowledgments	ix
	Color Plates.....	xiii
CHAPTER 1	Introduction and Organization of the Nervous System	1
CHAPTER 2	The Neurobiology of the Neuron and the Neuroglia.....	31
CHAPTER 3	Nerve Fibers, Peripheral Nerves, Receptor and Effector Endings, Dermatomes, and Muscle Activity	69
CHAPTER 4	The Spinal Cord and the Ascending and Descending Tracts	133
CHAPTER 5	The Brainstem	185
CHAPTER 6	The Cerebellum and Its Connections	219
CHAPTER 7	The Cerebrum.....	241
CHAPTER 8	The Structure and Functional Localization of the Cerebral Cortex ...	275
CHAPTER 9	The Reticular Formation and the Limbic System	297
CHAPTER 10	The Basal Nuclei (Basal Ganglia) and Their Connections	309
CHAPTER 11	The Cranial Nerve Nuclei and Their Central Connections and Distribution.....	325
CHAPTER 12	The Thalamus and Its Connections.....	365
CHAPTER 13	The Hypothalamus and Its Connections.....	377
CHAPTER 14	The Autonomic Nervous System	391
CHAPTER 15	The Meninges of the Brain and Spinal Cord.....	423

CHAPTER 16	The Ventricular System, the Cerebrospinal Fluid, and the Blood-Brain and Blood-Cerebrospinal Fluid Barriers	439
CHAPTER 17	The Blood Supply of the Brain and Spinal Cord	469
CHAPTER 18	The Development of the Nervous System	497
	Appendix	517
	Index	525